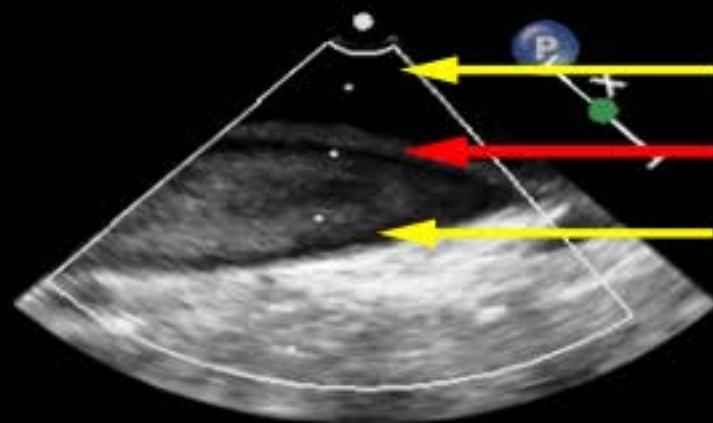




True Lumen

Dissection Flap

False Lumen with Spontaneous Echo Contrast



Systole

True Lumen

Dissection Flap

False Lumen with Spontaneous Echo Contrast

Systole

PAT T: 37.0C
TEE T: 38.9C

75mm/s

71bpm