

Figure 3.



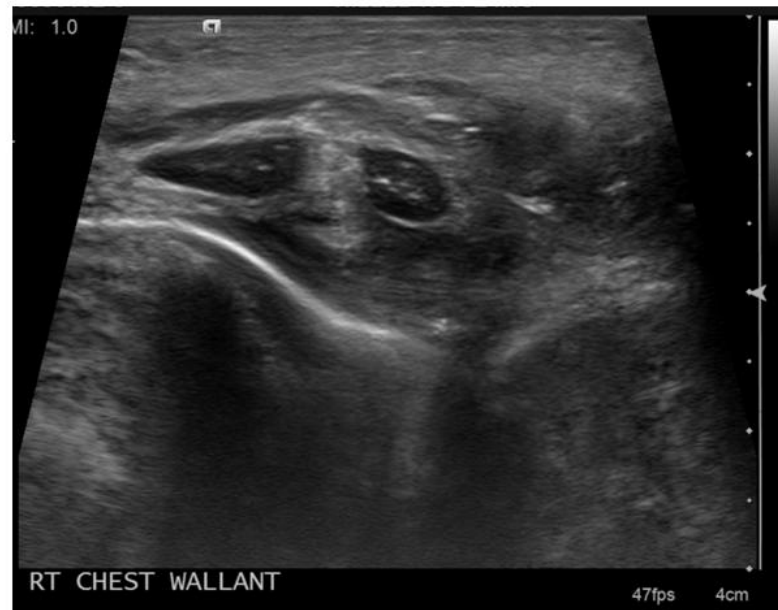

Supplemental Digital Content 3. Fig. 3 - Ultrasound of the right anterior chest wall. Gray scale image taken with a linear array transducer shows thickening of the deeper soft tissues around the fibrous part of the lower rib.