Copyright © by The Journal of Bone and Joint Surgery, Incorporated Silldorff et al.

 $Effect of Supraspinatus \ Tendon \ Injury \ on \ Supraspinatus \ and \ Infraspinatus \ Muscle \ Passive \ Tension \ and \ Associated \ Biochemistry \ http://dx.doi.org/10.2106/JBJS.M.01315$ 

Page 1 of 1

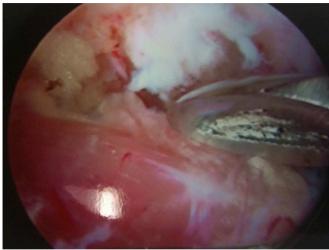

Fig. E-1
Arthroscopic image of the supraspinatus muscle and the rongeur just before specimen harvest.