Copyright © by The Journal of Bone and Joint Surgery, Incorporated Glazebrook et al.

PROXIMAL OPENING WEDGE OSTEOTOMY WITH WEDGE-PLATE FIXATION COMPARED WITH PROXIMAL CHEVRON OSTEOTOMY FOR THE TREATMENT OF ... http://dx.doi.org/10.2106/JBJS.M.00231

Page 1 of 1

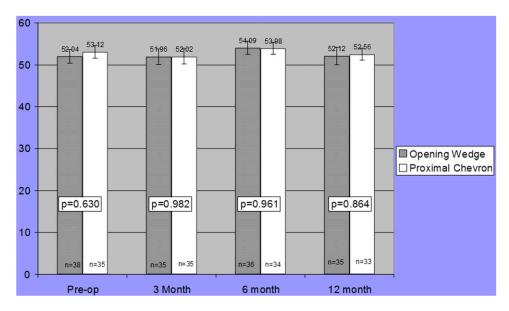

Fig. E-1

Short Form-36 mental component scores preoperatively and at three, six, and twelve months postoperatively for patients managed with a proximal opening wedge osteotomy or a proximal chevron osteotomy.