Copyright @ by The Journal of Bone and Joint Surgery, Incorporated

KIM ET AI

 $Local\ Administration\ of\ Bone\ Morphogenetic\ Protein-2\ and\ Bisphosphonate\ During\ Non-Weight-Bearing\ Treatment\ of\ Ischemic\ \dots\ http://dx.doi.org/10.2106/JBJS.M.01361$

Page 1 of 1

Heterotopic Ossification Grading

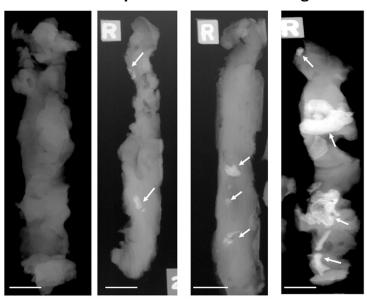

	Grade 0	Grade 1	Grade 2	Grade 3
	None	<1cm and <5 nodules	<1 cm and 5-10 nodules	≥1 cm or >10 nodules
ВМР	6	0	0	0
BMP+IB	2	2	1	1

Fig. E-1Heterotopic ossification grading system used to grade the amount of heterotopic ossification (arrows) observed on the radiographs of hip capsules. Of the twelve hips treated with either BMP or BMP+IB, two had Grade-1; one, Grade-2; and one, Grade-3 heterotopic ossification. Scale bar = 1 cm. BMP = bone morphogenetic protein, and IB = ibandronate.