Copyright © by The Journal of Bone and Joint Surgery, Incorporated Duivenvoorden et al. Comparison of Closing-Wedge and Opening-Wedge High Tibial Osteotomy for Medial Compartment Osteoarthritis of the Knee http://dx.doi.org/10.2106/JBJS.M.00786 Page 1 of 1

 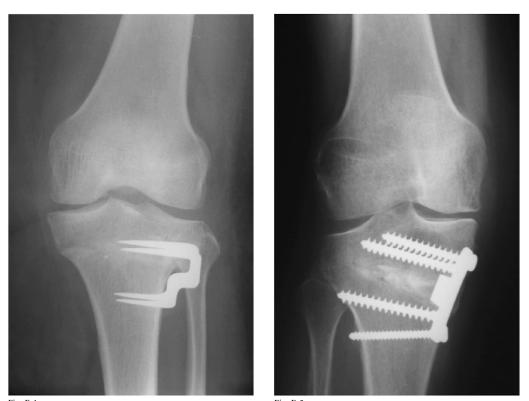 Fig. E-1
 Fig. E-2

 Fig. E-1 Closing-wedge high tibial osteotomy site stabilized by two staples.
 Fig. E-2 Opening-wedge high tibial osteotomy site stabilized by a Puddu plate.