Copyright © by The Journal of Bone and Joint Surgery, Incorporated Mak et al. A Translational Study of the Neoplastic Cells of Giant Cell Tumor of Bone Following Neoadjuvant Denosumab http://dx.doi.org/10.2106/JBJS.M.01332 Page 1 of 1



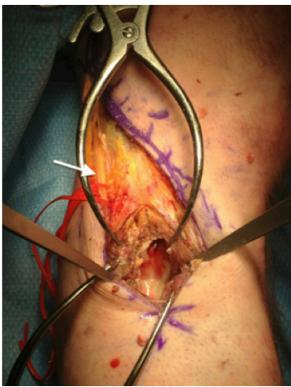

Fig. E-1

Case 1. Intraoperative photograph showing the cortical window used for the intralesional curettage and high-speed burring. The common peroneal nerve has been isolated in the red vessel loops (arrow).