Copyright © by The Journal of Bone and Joint Surgery, Incorporated Harnroongroj et al. The Talar Body Prosthesis: Results at Ten to Thirty-six Years of Follow-up http://dx.doi.org/10.2106/JBJS.M.00377 Page 1 of 1



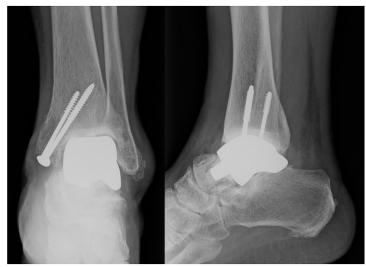

Fig. E-1 Radiographs made twenty-two years after insertion of a prosthesis with a cemented stem. The prosthesis is well seated in the ankle mortise, with good stem fixation and no distal advancement. The tibiotalar joint space is <1 mm. There is periprosthetic heterotopic ossification at the posterior tail of the prosthesis and sclerosis of the subchondral bone at the distal aspect of the tibia and the calcaneus.