Copyright © by The Journal of Bone and Joint Surgery, Incorporated Zelle et al. Primary Arthrodesis of the Tibiotalar Joint in Severely Comminuted High-Energy Pilon Fractures http://dx.doi.org/10.2106/JBJS.M.00544 Page 1 of 2





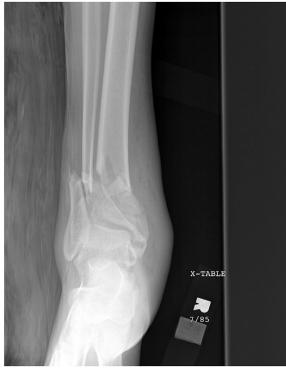

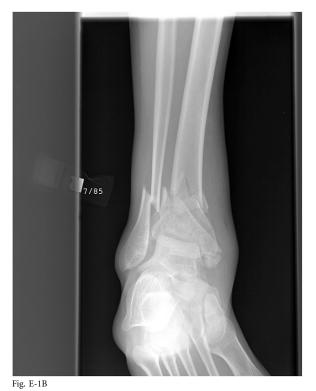

Fig. E-1A





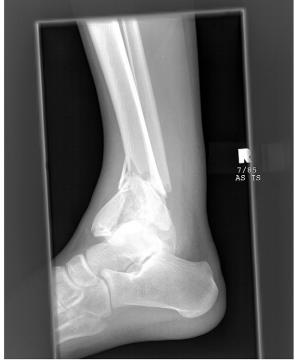

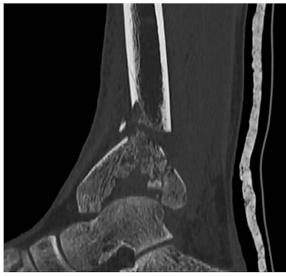

Fig. E-1C

Fig. E-1D

Figs. E-1A through E-1F Radiographs and CT scan of the ankle. Figs. E-1A through E-1C Preoperative radiographs with anteroposterior, mortise, and lateral views of the ankle. Fig. E-1D CT scan demonstrating a comminuted pilon fracture with severe articular impaction.

Copyright © by The Journal of Bone and Joint Surgery, Incorporated Zelle et al. Primary Arthrodesis of the Tibiotalar Joint in Severely Comminuted High-Energy Pilon Fractures http://dx.doi.org/10.2106/JBJS.M.00544 Page 2 of 2

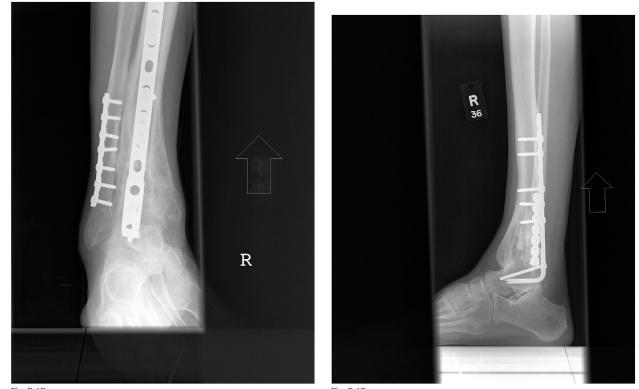

Fig. E-1E Fig. E-1F Figs. E-1F Figs. E-1F Postoperative radiographs demonstrating consolidated tibiotalar arthrodesis at the 5.5-year follow-up.