Copyright © by The Journal of Bone and Joint Surgery, Incorporated Shea et al.

Anatomical Dissection and CT Imaging of the Posterior Cruciate and Lateral Collateral Ligaments in Skeletally Immature Cadaver  $\dots$  http://dx.doi.org/10.2106/JBJS.M.00713

Page 1 of 1



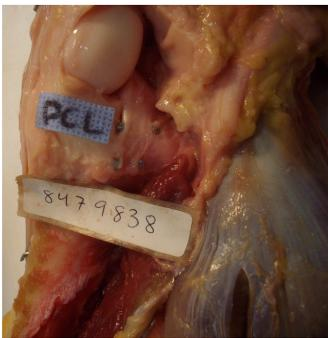

Fig. E-1
Photograph during gross dissection of the proximal aspect of the tibia in a specimen (eleven years at death). Four metallic pins outline the tibial insertion footprint of the PCL.

TABLE E-1 Specimen Demographic Data				
Group	Specimen No.	Age at Death	Sex	Knee Side
Infants	1	1 mo	F	Right
	2	11 mo	М	Right
	3	11 mo	М	Left
Children	4	8 yr	М	Right
	5	10 yr	F	Left
	6	11 yr	М	Right
	7	11 yr	М	Left