Copyright © by The Journal of Bone and Joint Surgery, Incorporated Tennant et al. Risks to the Blood Supply of the Talus with Four Methods of Total Ankle Arthroplasty http://dx.doi.org/10.2106/JBJS.M.01008 Page 1 of 1

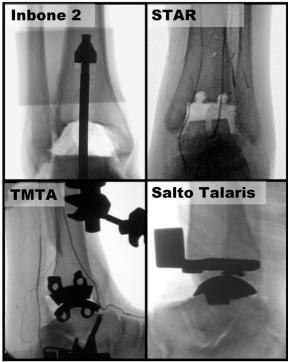

Fig. E-1

Fluoroscopic visualization of the cadaveric procedures with the four total ankle arthroplasty implants.