Copyright © by The Journal of Bone and Joint Surgery, Incorporated Abolghasemian et al. Hips with Synovial Chondromatosis May Display the Features of Femoroacetabular Impingement http://dx.doi.org/10.2106/JBJS.L.01550 Page 1 of 1



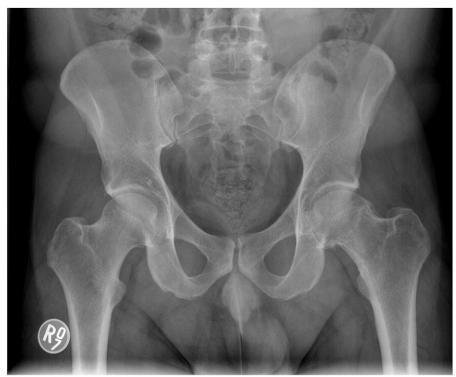

Fig. E-1A



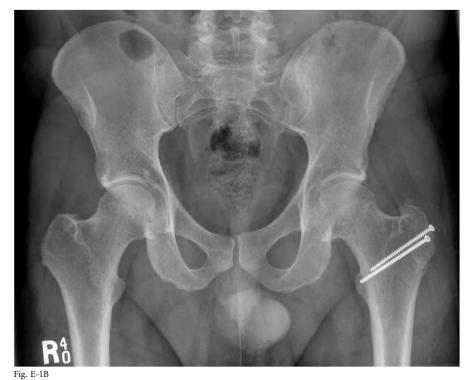

Figs. E-1A and **E-1B** Case 5. **Fig. E-1A** Preoperative anteroposterior pelvic radiograph showing no evidence of synovial chondromatosis other than subtle haziness in the acetabular fossa. **Fig. E-1B** Postoperative radiograph after reshaping of the proximal aspect of the femur.