COPYRIGHT © BY THE JOURNAL OF BONE AND JOINT SURGERY, INCORPORATED
SCHMITZ ET AL.
SPECTRUM OF RADIOGRAPHIC FEMOROACETABULAR IMPINGEMENT MORPHOLOGY IN ADOLESCENTS AND YOUNG ADULTS: AN EOS-BASED...
http://dx.doi.org/10.2106/JBJS.L.01030
Page 1 of 2



 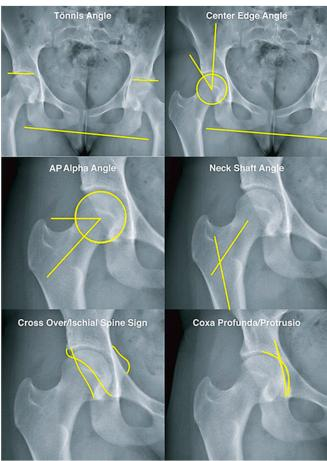 $\overline{\text{Fig. E-1}}$ Examples of the radiographic parameters studied. AP = anteroposterior.

	No. of Patients	Mean Age (yr)	Age Range (yr)
Group with scoliosis	45	16.3	10.2-24.6
Female	22	16.3	10.2-24.6
Male	23	16.3	12.1-20.8
Group without scoliosis	45	15.5	12.1-18.0
Female	23	15.5	12.1-18.0
Male	22	15.6	13.3-17.3
Female	23	15.5	12

Copyright © by The Journal of Bone and Joint Surgery, Incorporated SCHMITZ ET AL. Spectrum of Radiographic Femoroacetabular Impingement Morphology in Adolescents and Young Adults: An EOS-Based... http://dx.doi.org/10.2106/JBJS.L.01030 Page 2 of 2

	Intraclass Correlation Coefficient or Kappa	Lower	Upper	P Value
Center-edge angle	0.916*	0.829	0.955	<0.001
Tönnis angle	0.879*	0.806	0.926	< 0.001
Anteroposterior alpha angle	0.575*	0.379	0.721	<0.001
Neck-shaft angle	0.753*	0.617	0.846	< 0.001
Coxa profunda	0.672†	0.437	0.907	<0.001
Acetabular crossover	0.706†	0.486	0.926	< 0.001