



Fig. E1-A

Example of comparative active mobility of a patient with complete Hill-Sachs remplissage and Bankart repair performed on the left shoulder. **Fig. E1-A** Active anterior elevation.



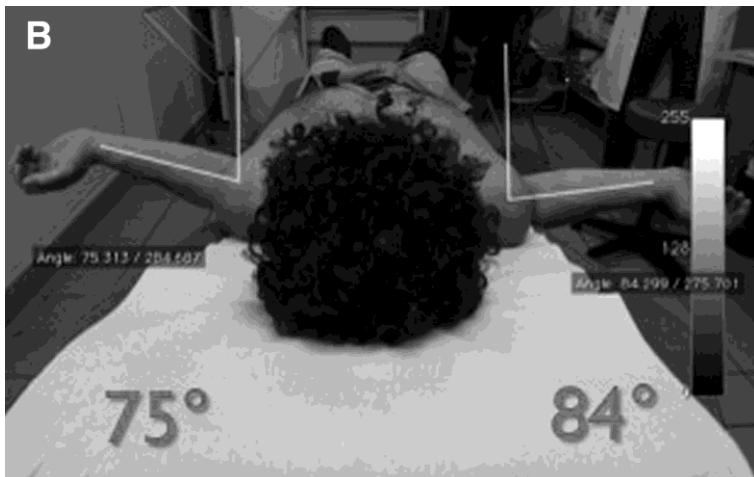

Fig. E1-B

External rotation at the side.

Fig. E1-C
External rotation in abduction.



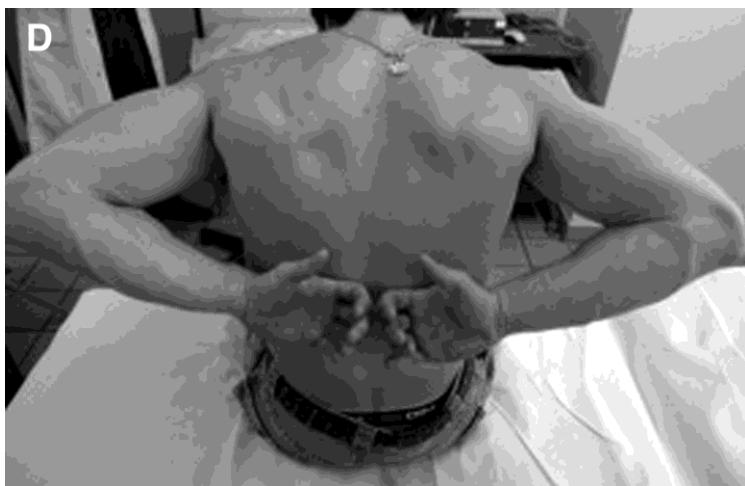

Fig. E1-D
Internal rotation.

Fig. E1-E
Internal rotation in abduction.