Copyright © by The Journal of Bone and Joint Surgery, Incorporated Coathup et al.

 $Long-Term\ Survival\ of\ Cemented\ Distal\ Femoral\ Endoprostheses\ with\ a\ Hydroxyapatite-Coated\ Collar\ http://dx.doi.org/10.2106/JBJS.L.00362$

Page 1 of 4

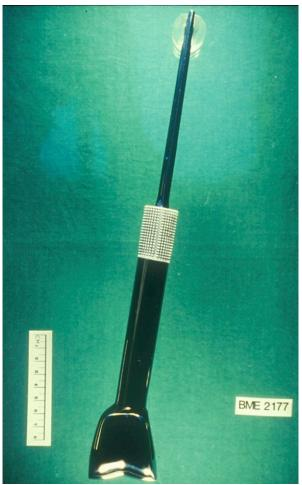

Fig. E-1 A distal femoral massive prosthesis with a hydroxyapatite-coated grooved ingrowth collar located at the implant-bone junction.

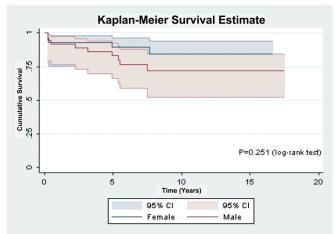

Fig. E-2 Kaplan-Meier survival analysis of distal femoral prostheses with respect to implant revision due to aseptic loosening (male and female patients combined).

Copyright © by The Journal of Bone and Joint Surgery, Incorporated Coathup et al.

 $Long-Term\ Survival\ of\ Cemented\ Distal\ Femoral\ Endoprostheses\ with\ a\ Hydroxyapatite-Coated\ Collar\ http://dx.doi.org/10.2106/JBJS.L.00362$

Page 2 of 4

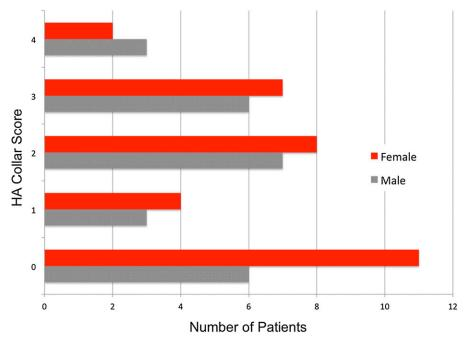

Fig. E-3
Graph showing the scores obtained with radiographic quantification of extracortical osteointegration at the collar in fifty-seven patients. HA = hydroxyapatite.

Copyright © by The Journal of Bone and Joint Surgery, Incorporated Coathup et al.

 $Long-Term\ Survival\ of\ Cemented\ Distal\ Femoral\ Endoprostheses\ with\ a\ Hydroxyapatite-Coated\ Collar\ http://dx.doi.org/10.2106/JBJS.L.00362$

Page 3 of 4



Fig. E-4
A distal femoral prosthesis retrieved three years and eight months post-operatively, showing extracortical bone growth over the shaft of the implant and within the hydroxyapatite grooves.

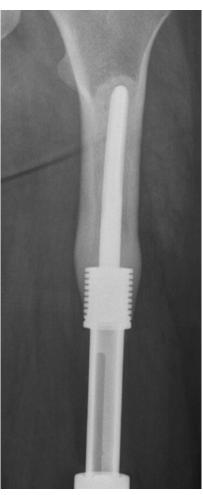

Fig. E-5
An extendible distal femoral bone tumor prosthesis at twelve years and three months in a patient who was nineteen years of age at implantation. Substantial extracortical osseous bridging is seen with extensive osteointegration of the collar.

Copyright © by The Journal of Bone and Joint Surgery, Incorporated

Coathup et al.

Long-Term Survival of Cemented Distal Femoral Endoprostheses with a Hydroxyapatite-Coated Collar http://dx.doi.org/10.2106/JBJS.L.00362

Page 4 of 4

| TABLE E-1 Patient Diagnoses at the Time of Surgery (N = 61) | | | | |
|---|-----------------|--------|--|--|
| | No. of Patients | | | |
| | Male | Female | | |
| Synovial sarcoma | 0 | 1 | | |
| Osteosarcoma | 8 | 17 | | |
| Malignant fibrous histiocytoma | 5 | 8 | | |
| Giant cell tumor | 7 | 1 | | |
| Ewing sarcoma | 0 | 1 | | |
| Chondrosarcoma | 6 | 6 | | |
| Chondroblastoma | 0 | 1 | | |

| | Patient Age (yr) | Sex | Diagnosis | Time to Implant Failure (yr |
|---------------------------|------------------|--------|--------------------------------|-----------------------------|
| Aseptic loosening (n = 5) | | | | |
| | 22 | Female | Osteosarcoma | 2 |
| | 33 | Female | Malignant fibrous histiocytoma | 6 |
| | 47 | Male | Chondrosarcoma | 6 |
| | 20 | Female | Osteosarcoma | 8 |
| | 24 | Female | Chondrosarcoma | 10 |
| nfection (n = 2) | | | | |
| | 24 | Male | Osteosarcoma | 4 |
| | 17 | Female | Osteosarcoma | 5 |
| mplant fracture (n = 2) | | | | |
| | 23 | Male | Osteosarcoma | 4 |
| | 40 | Female | Malignant fibrous histiocytoma | 4 |