Copyright © by The Journal of Bone and Joint Surgery, Incorporated Pill et al Chronic Symptomatic Os Subfibulare in Children http://dx.doi.org/10.2106/JBJS.L.00847 Page 1 of 2

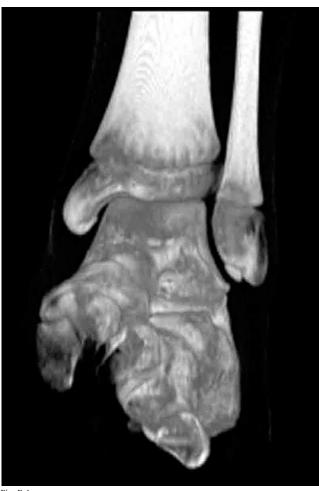

Fig. E-1 Three-dimensional CT scan showing a displaced os subfibulare. CT scans helped to characterize the local anatomy.

Copyright © by The Journal of Bone and Joint Surgery, Incorporated Pill et al Chronic Symptomatic Os Subfibulare in Children http://dx.doi.org/10.2106/JBJS.L.00847 Page 2 of 2



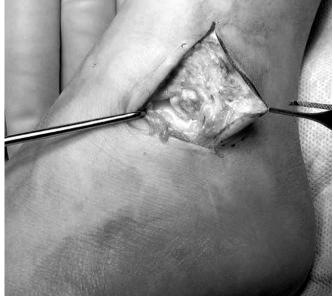

Fig. E-2A

Fig. E-2B

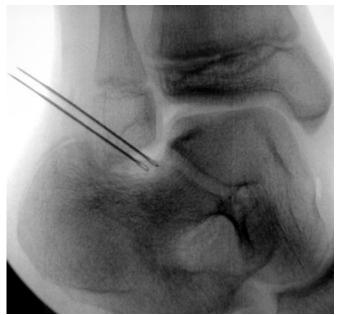

Fig. E-2C

Figs. E-2A, E-2B, and E-2C Intraoperative photographs and radiographs. **Fig. E-2A** Removed displaced os subfibulare. **Fig. E-2B** Debrided fibular bed. **Fig. E-2C** Keith needles placed in the fibular epiphysis for passing and anchoring anterior talofibular and/or calcaneofibular ligament sutures.