Copyright © by The Journal of Bone and Joint Surgery, Incorporated Lyon et al.

EFFICACY AND SAFETY OF RECOMBINANT HUMAN BONE MORPHOGENETIC PROTEIN-2/CALCIUM PHOSPHATE MATRIX FOR CLOSED TIBIAL DIAPHYSEAL ... http://dx.doi.org/10.2106/JBJS.L.01545 Page 1 of 1



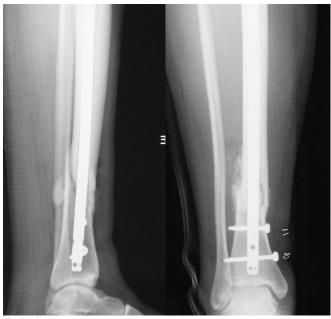

Fig. E-1

Postoperative orthogonal radiographs of the reduced fracture showing lateral, medial, and posterior placement of the test article.