COPYRIGHT © BY THE JOURNAL OF BONE AND JOINT SURGERY, INCORPORATED HYER ET AL

 $Quantitative \ Assessment \ of \ the \ Yield \ of \ Osteoblastic \ Connective \ Tissue \ Progenitors \ in \ Bone \ Marrow \ Aspirate \ from \ the \ Iliac \ Crest, \dots \ http://dx.doi.org/10.2106/JBJS.L.01529$

Page 1 of 1



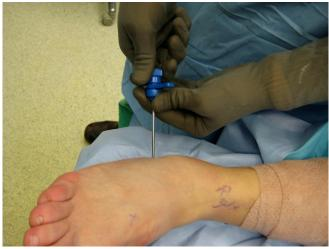

Fig. E-1

Bone marrow aspirate harvesting from the lateral aspect of the calcaneus.