Copyright © 2019 The Authors. Published by The Journal of Bone and Joint Surgery, Incorporated Yahara et al.

Three-Dimensional Computed Tomography Analysis of Spinal Canal Length Increase After Surgery for Adolescent Idiopathic Scoliosis. A Multicenter Study http://dx.doi.org/10.2106/JBJS.18.00531

Page 1

## **Appendix**

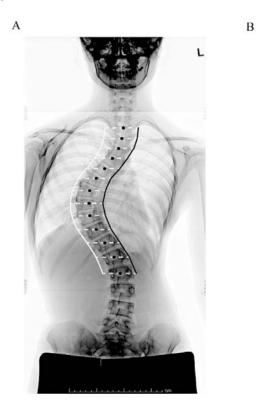

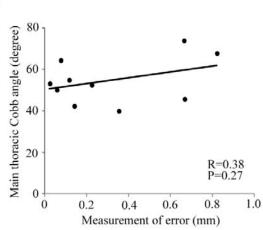

Fig. E-1 Figs. E-1A and E-1B Measurement of the error between straight and curved lines. Fig. E-1A A representative radiograph showing the measurement of 2 different lines. White line = curved-line measurement, black line = straight-line measurement, and black dots = anchor points. Fig. E-1B Correlation between the Cobb angle and the error between the curved and straight-line measurements (n = 10).