Minimizing Scar Formation After Common Orthopaedic Surgeries

Hypertrophic scars often occur when incisions are made perpendicular to skinfolds, based on classical guidelines

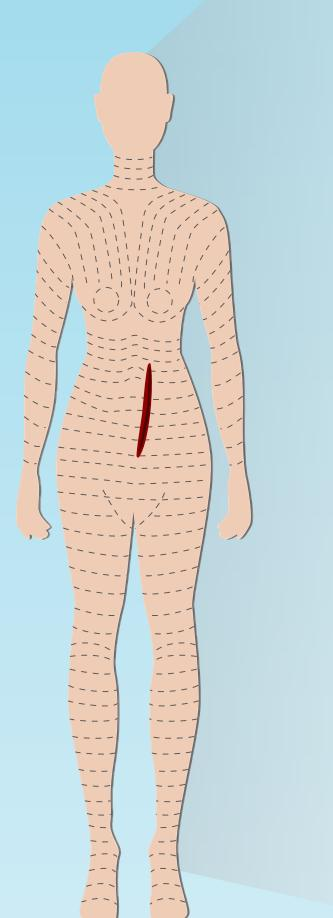

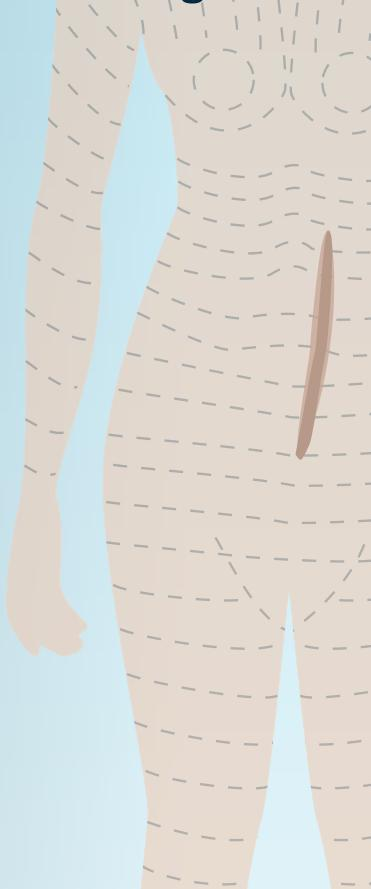

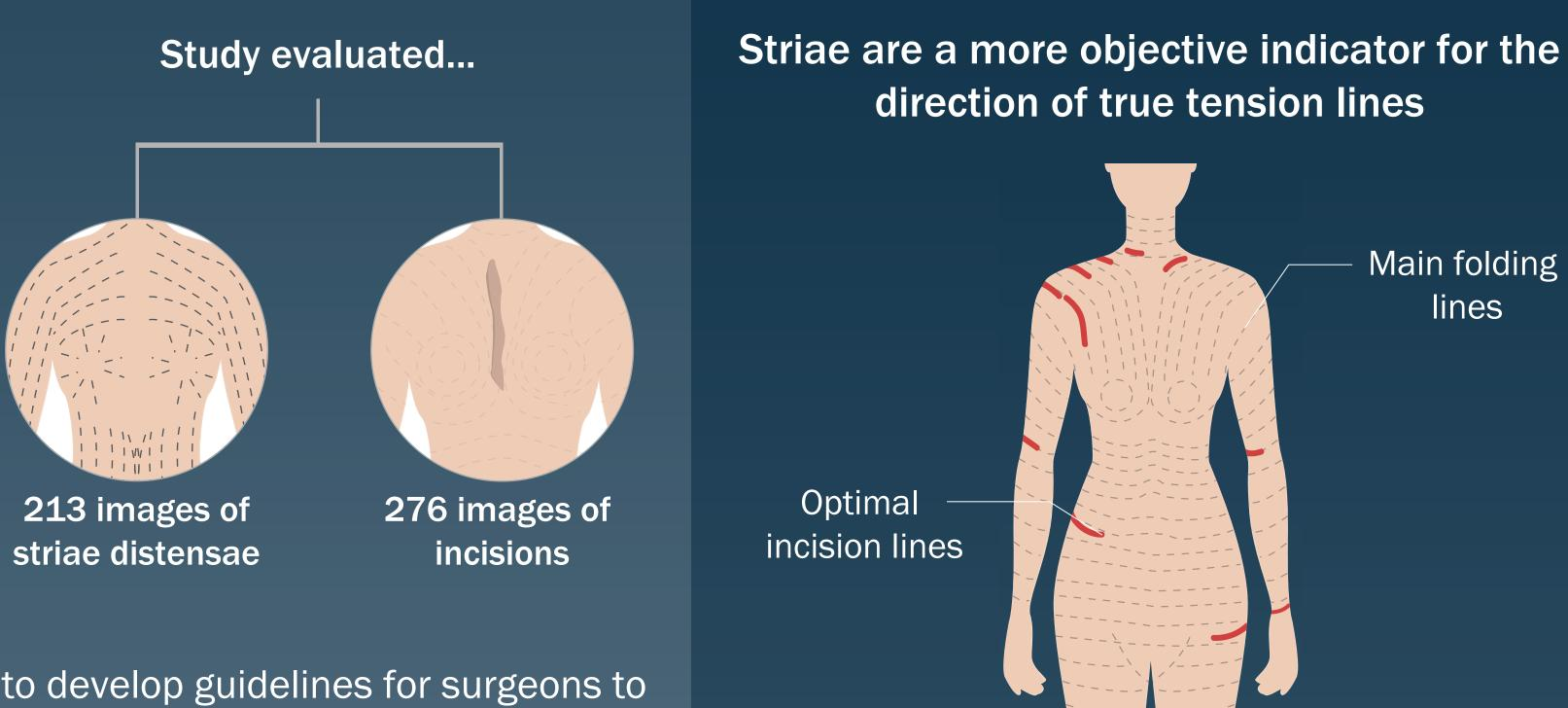

...to develop guidelines for surgeons to avoid hypertrophic scars when making common orthopaedic incisions

Surgeons should comprehensively consider the target site and direction of underlying muscles, nerves and vessels to minimize hypertrophic scarring

Minimal Scar Formation After Orthopaedic Skin Incisions Along Main Folding Lines

Lemperle et al. (2019)

DOI: 10.2106/JBJS.18.00331

For clinical, educational, or research purposes, free reuse of the image is permitted with appropriate attribution to the published article as the original source. Reproduction of the image for any commercial use requires permission from healthpermissions@wolterskluwer.com

Optimal incision lines should be determined by following the main folding lines of the skin

www.jbjs.org

f theJBJS



© 2019 Journal of Bone & Joint Surgery, Inc. (JBJS)



Main folding lines



