

PYODERMA GANGRENOSUM AFTER AUGMENTATION MASTOPEXY

Soncini, AJ; Salles, AG; Frizzo Neto, JA; Gemperli, R

Patient GAV , 19-years-old. Pre-operative. Mastopexy with 240ml silicon breast implants



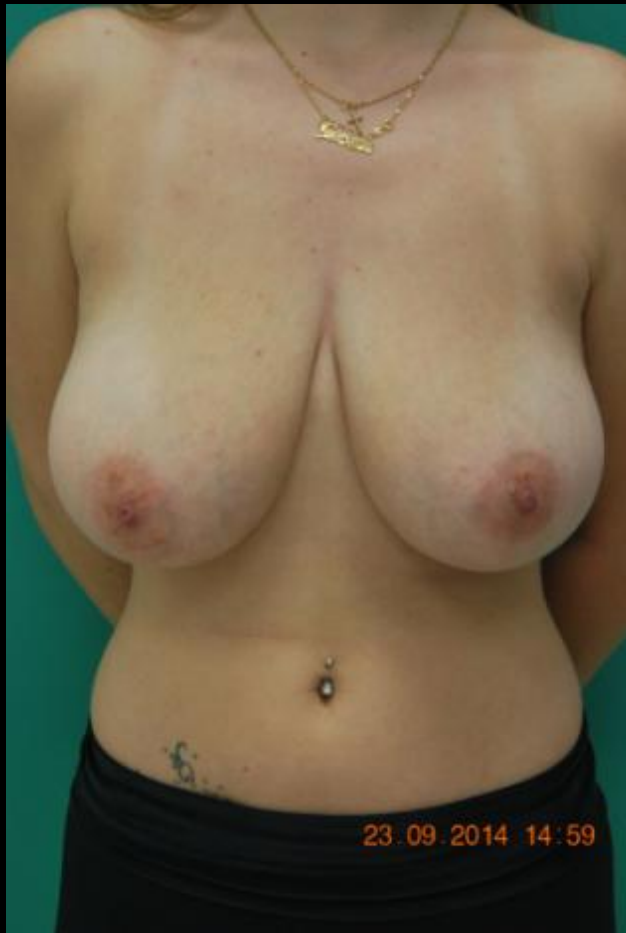

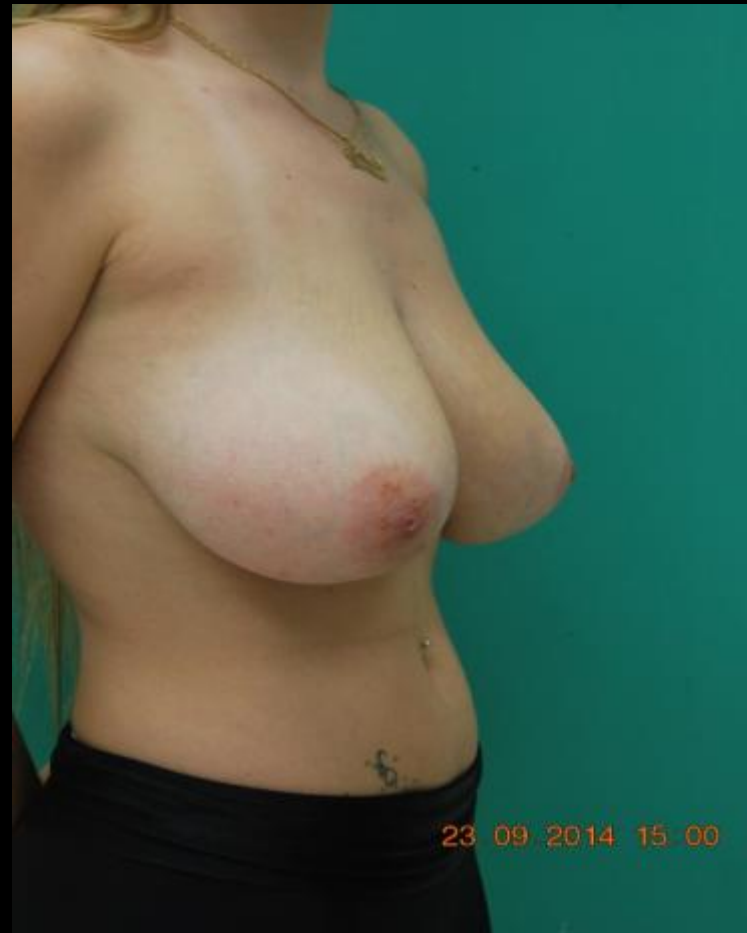

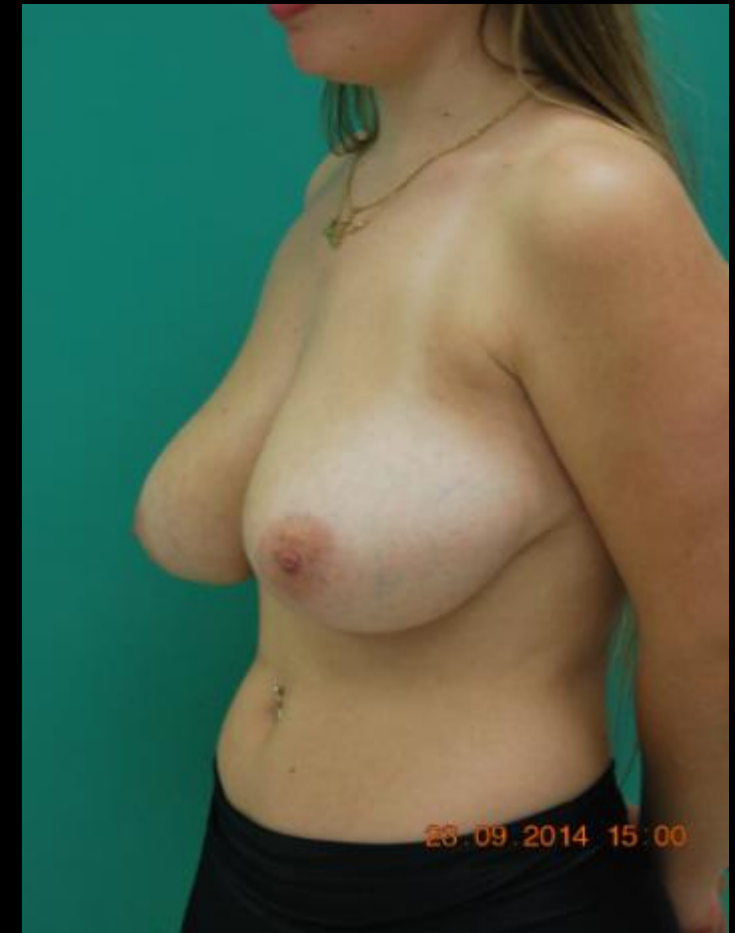

PATIENT GAV

DAY 7



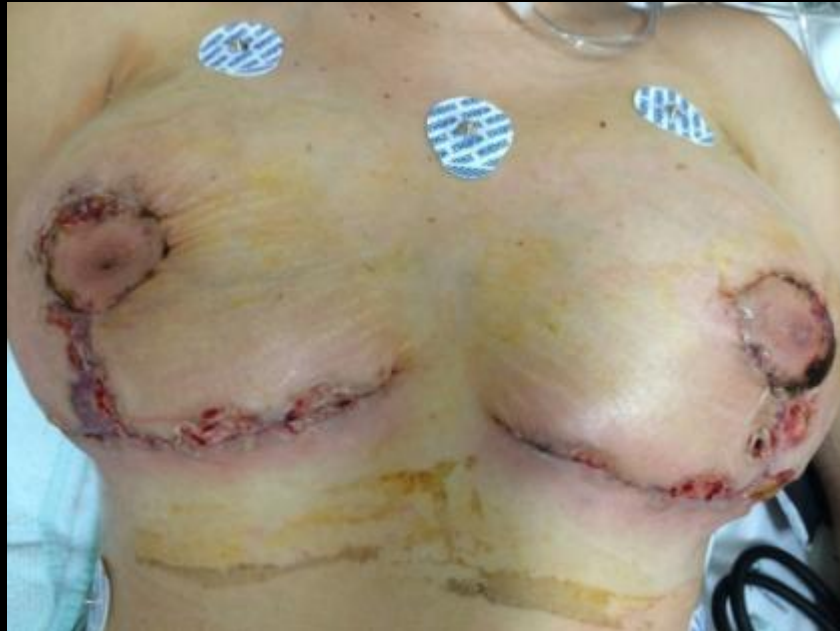

DAY 8



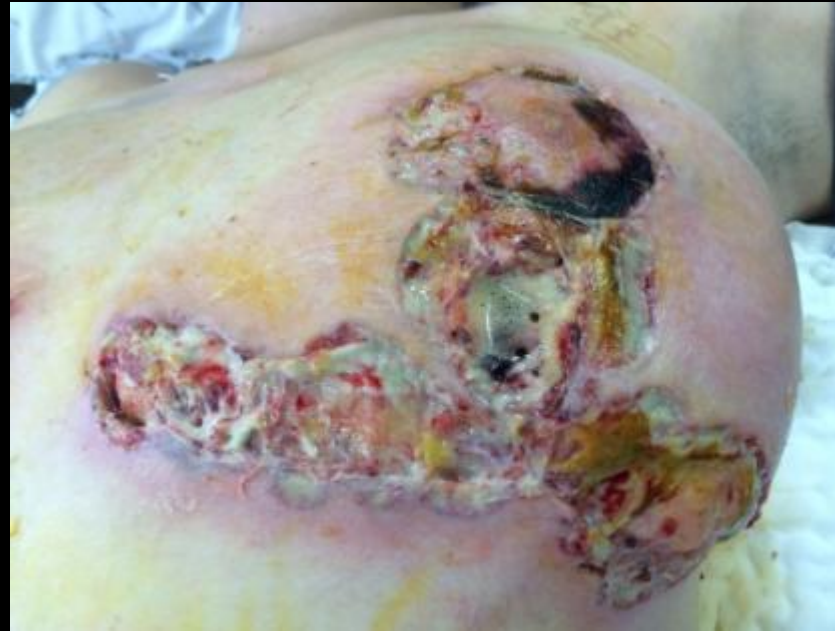

DAY 8



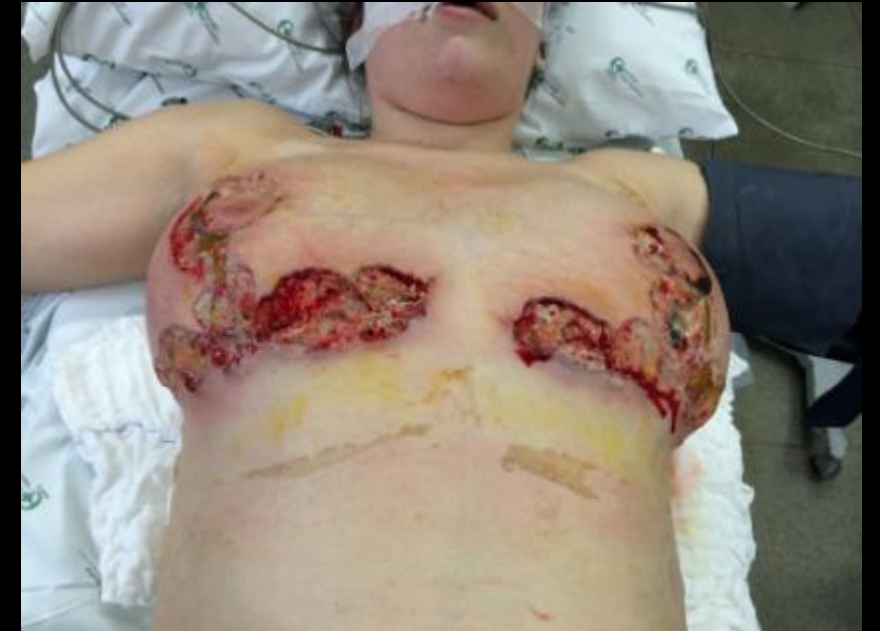

PATIENT GAV

DAY 8



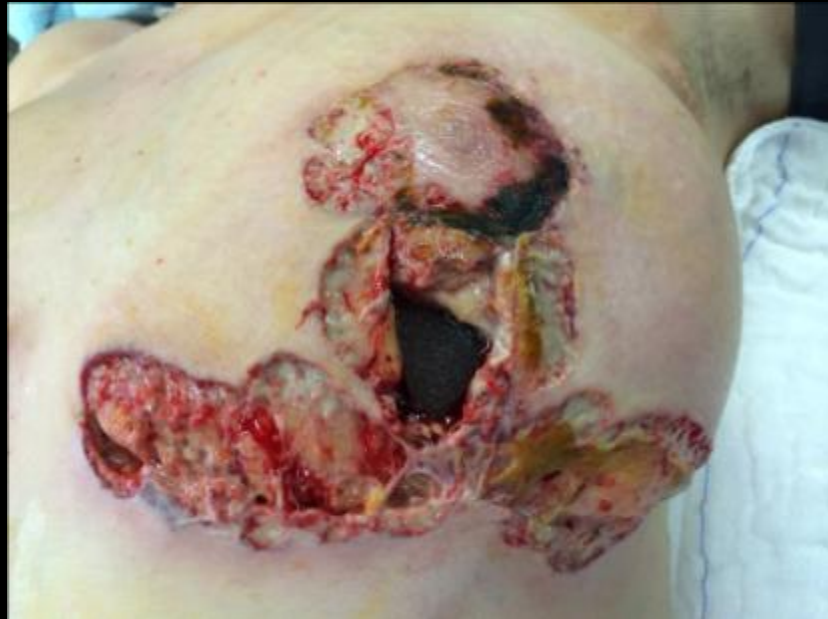

DAY 8 - IMPLANTS REMOVED



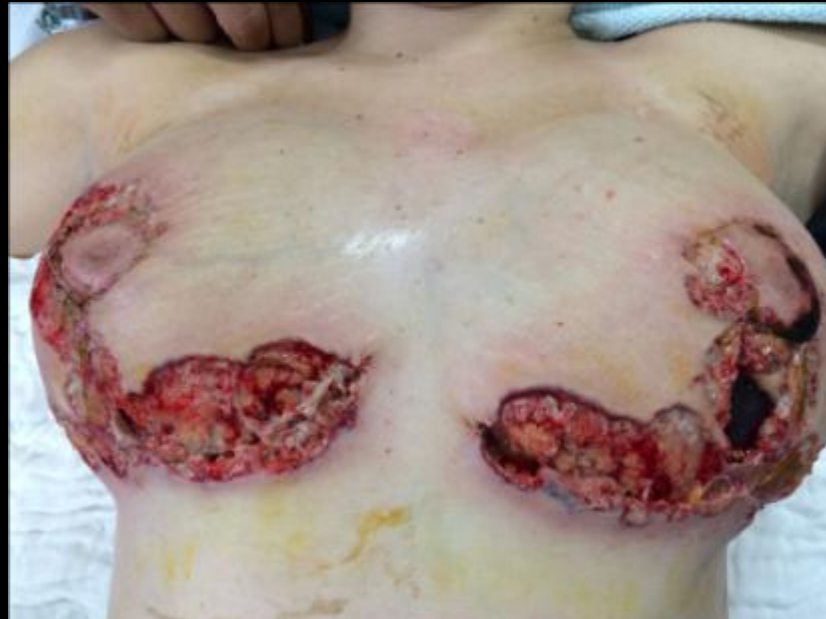

DAY 9



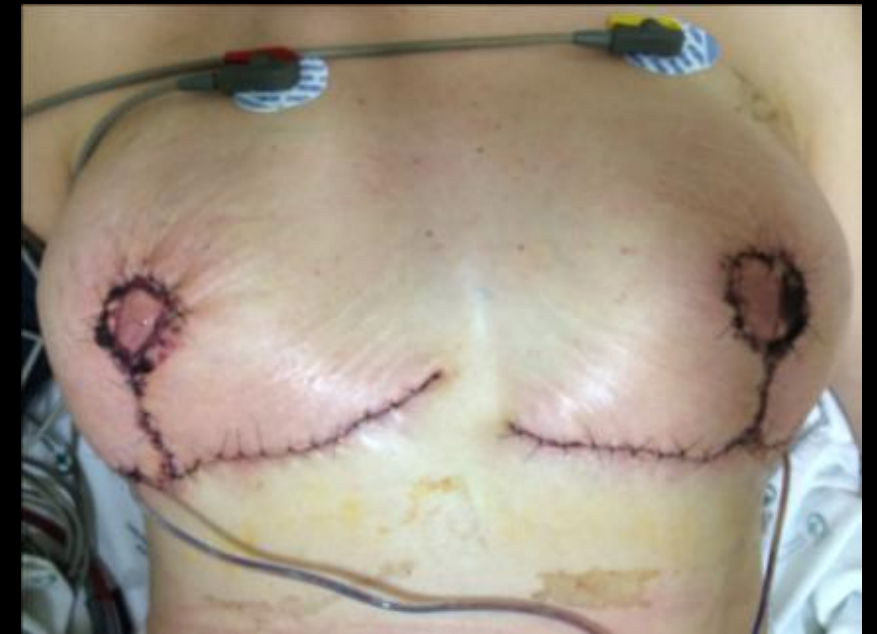

PATIENT GAV

DAY 11

13 (5 DAYS AFTER REMOVAL OF BREAST IMPLANTS)



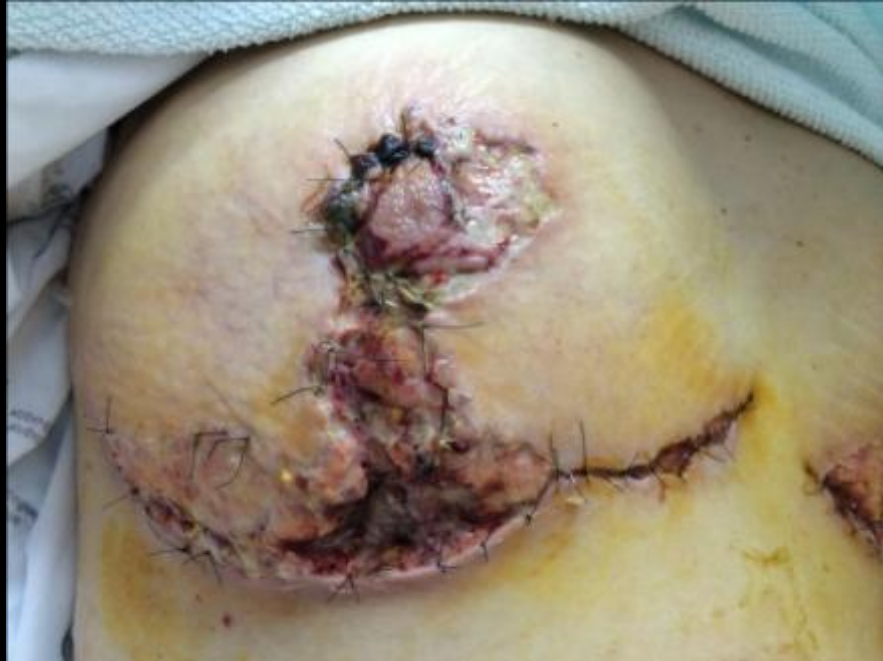

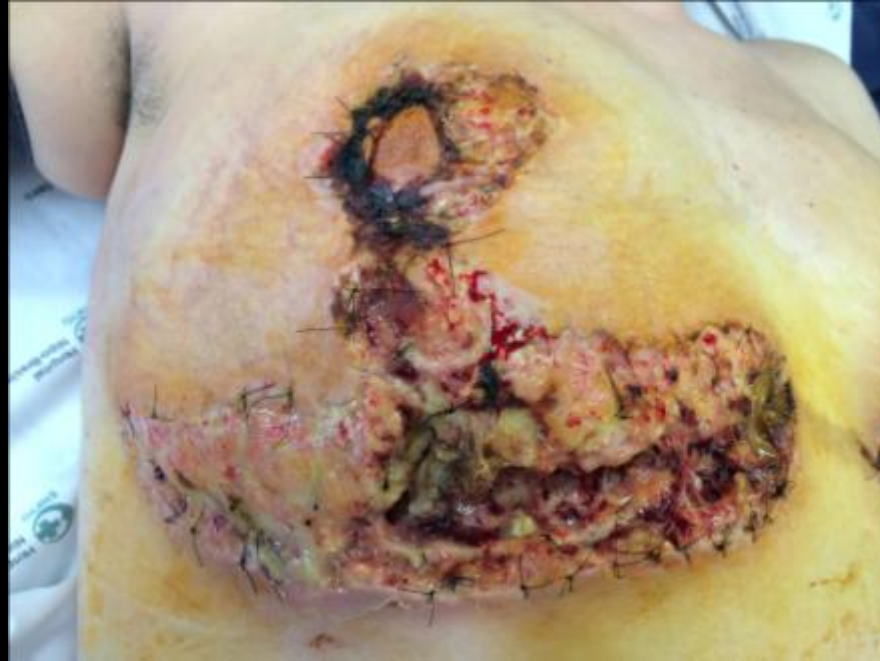

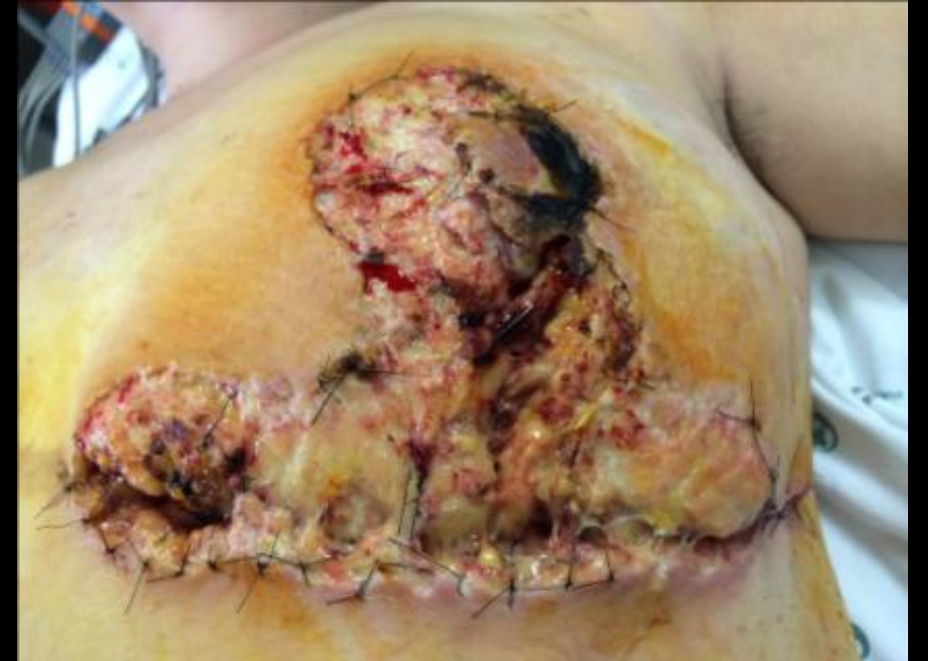

PATIENT GAV

Dermatitis, diffuse neutrophilic panniculitis and necrosis



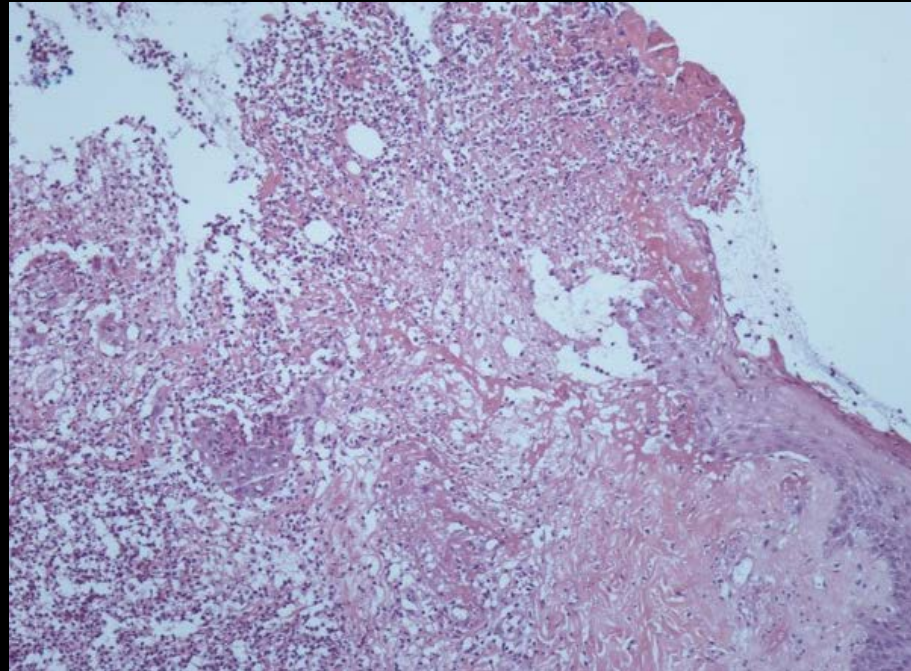

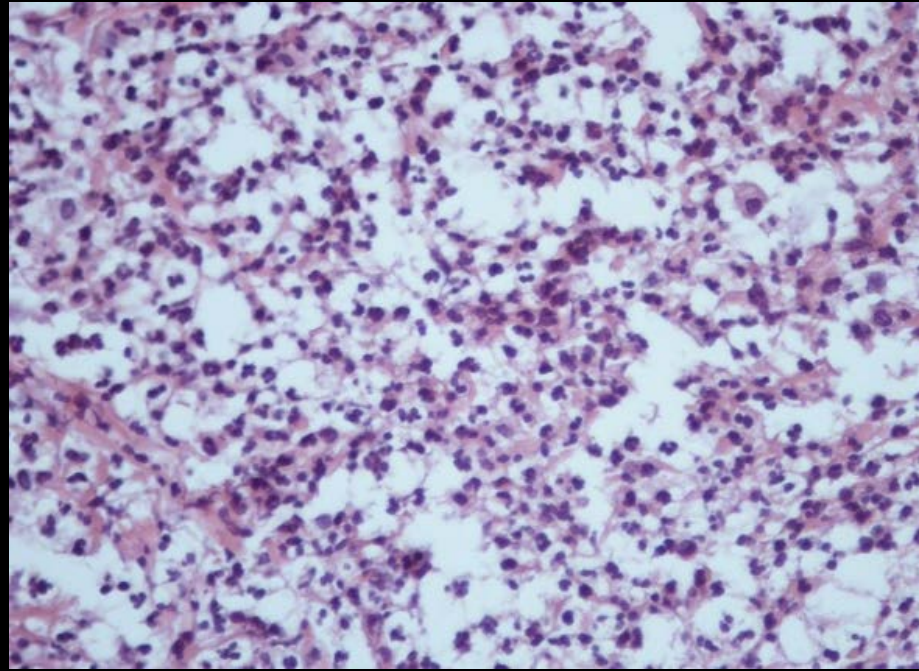

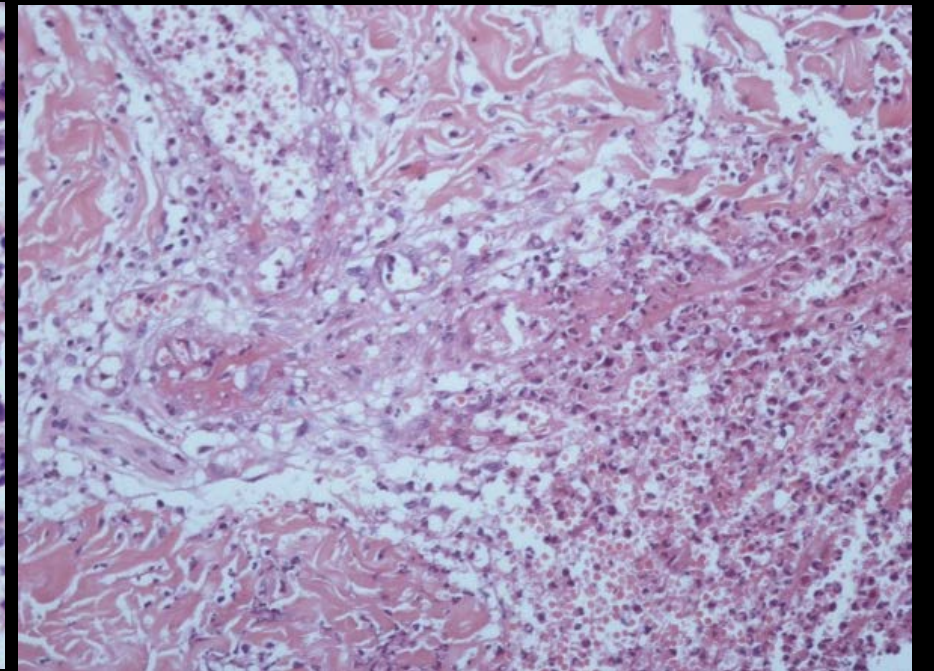

PATIENT GAV

DAY 13 – after debridement and first VAC (Vacuum-Assisted Closure) with silver foam



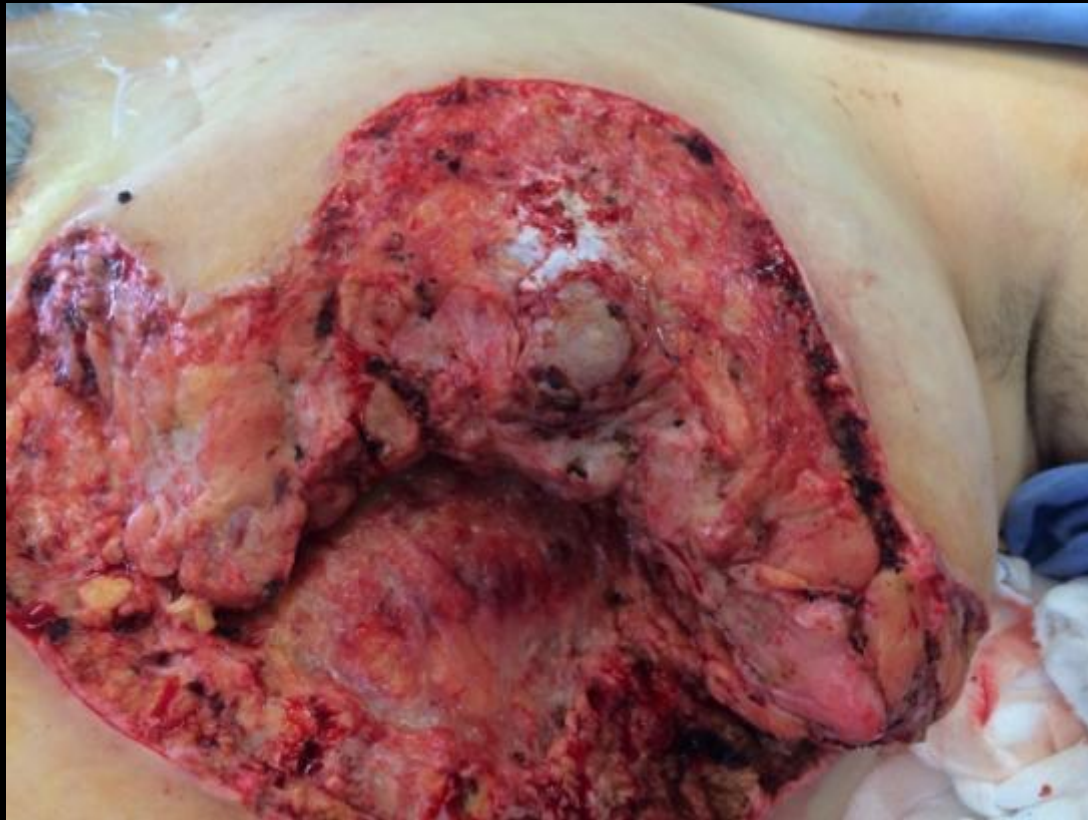

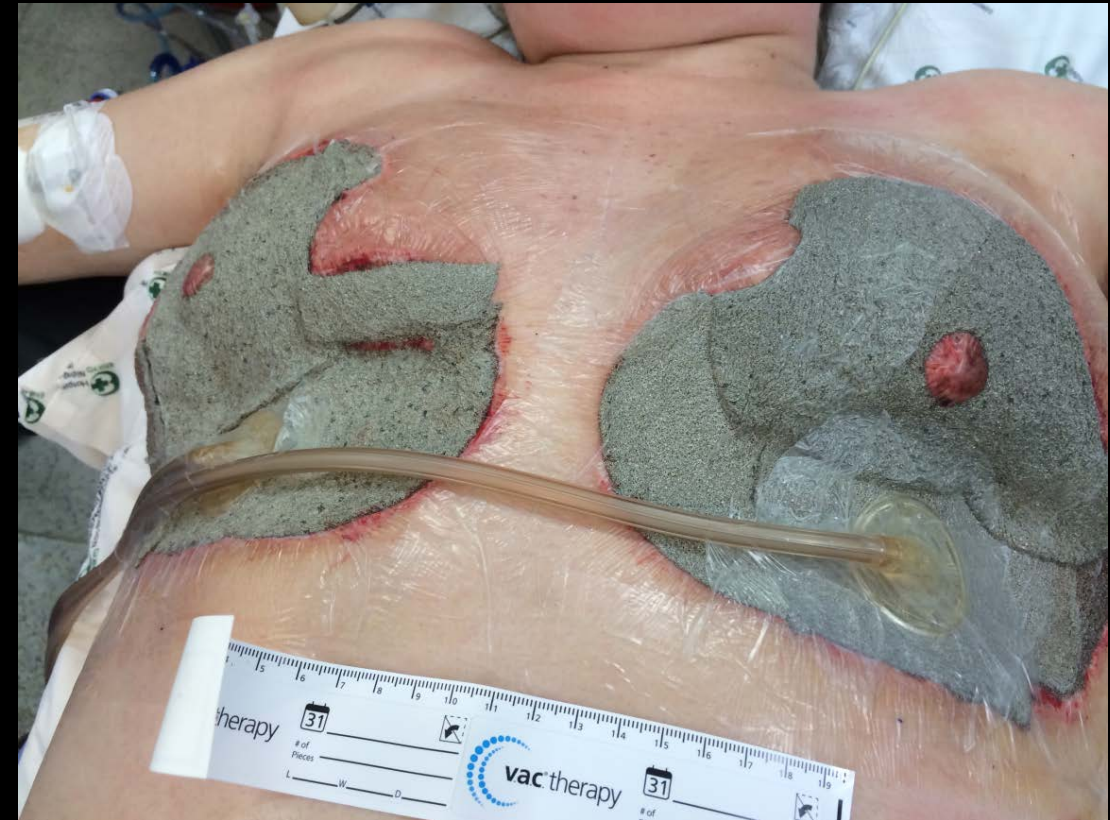

PATIENT GAV

DAY 15 – 2 DAYS AFTER FIRST VAC



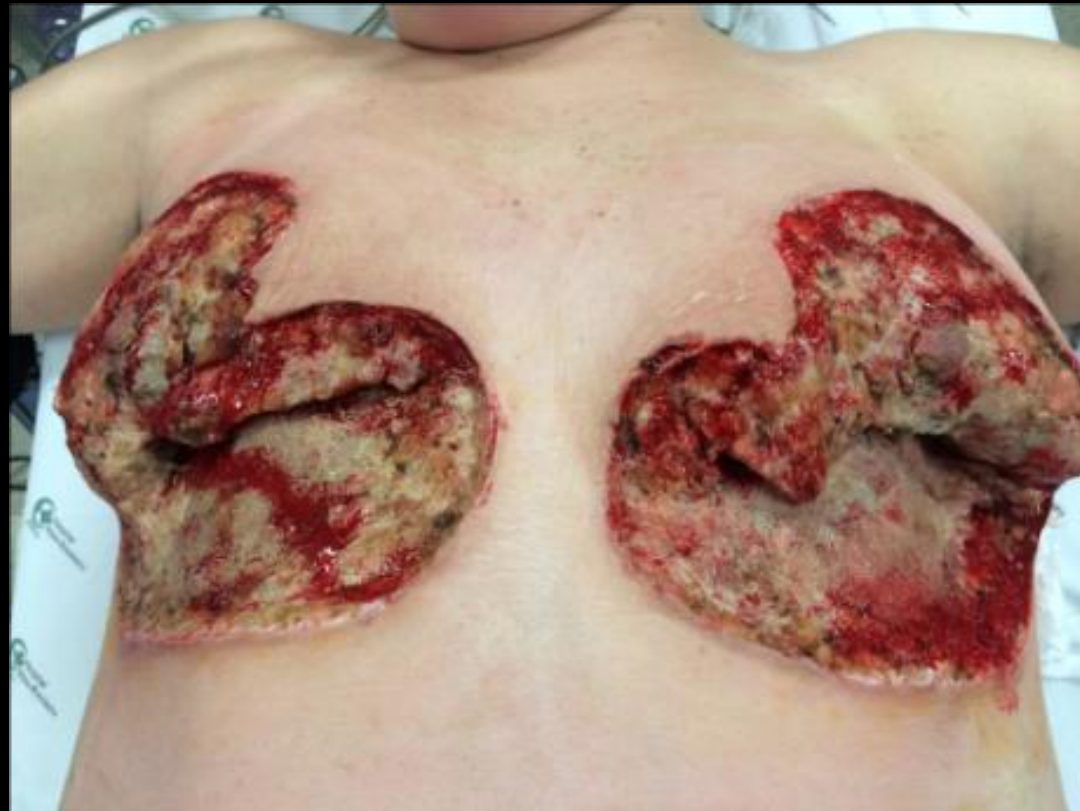

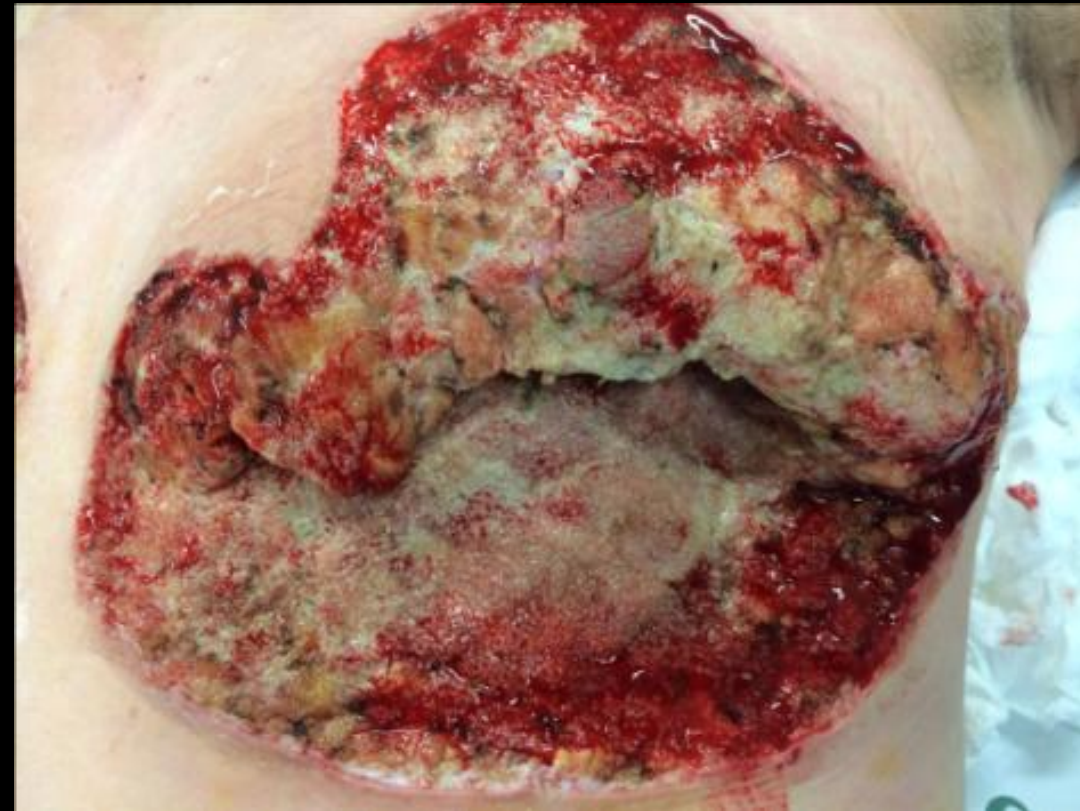

PATIENT GAV

DAY 15 – 2 DAYS AFTER FIRST VAC AND SUPERFICIAL DEBRIDEMENT



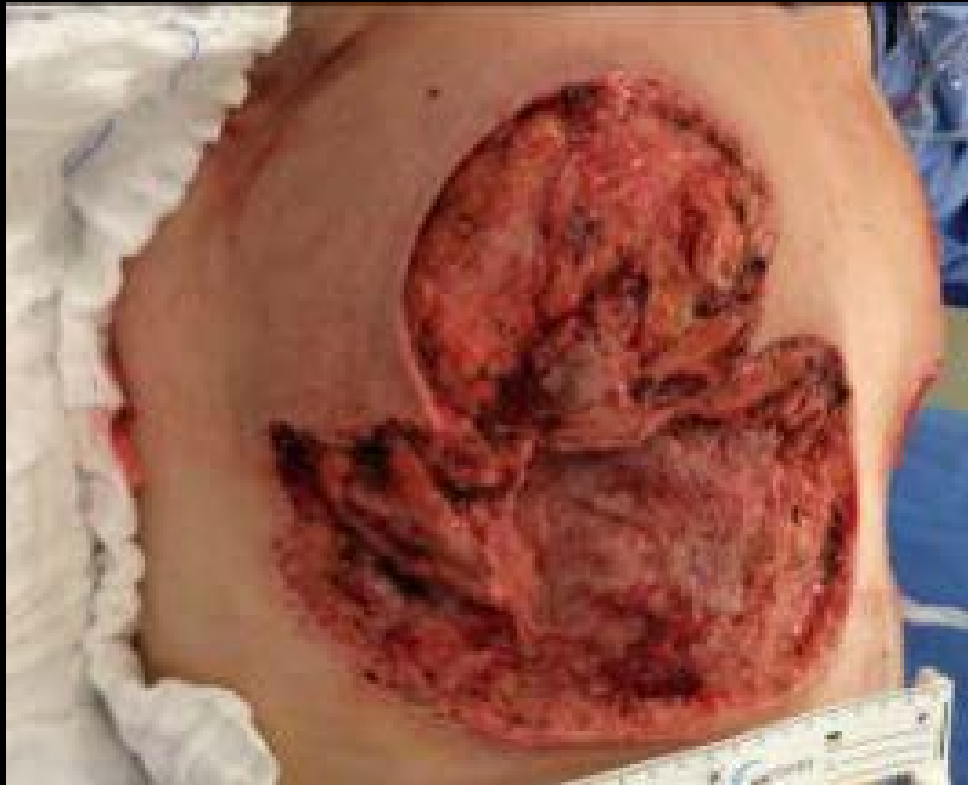

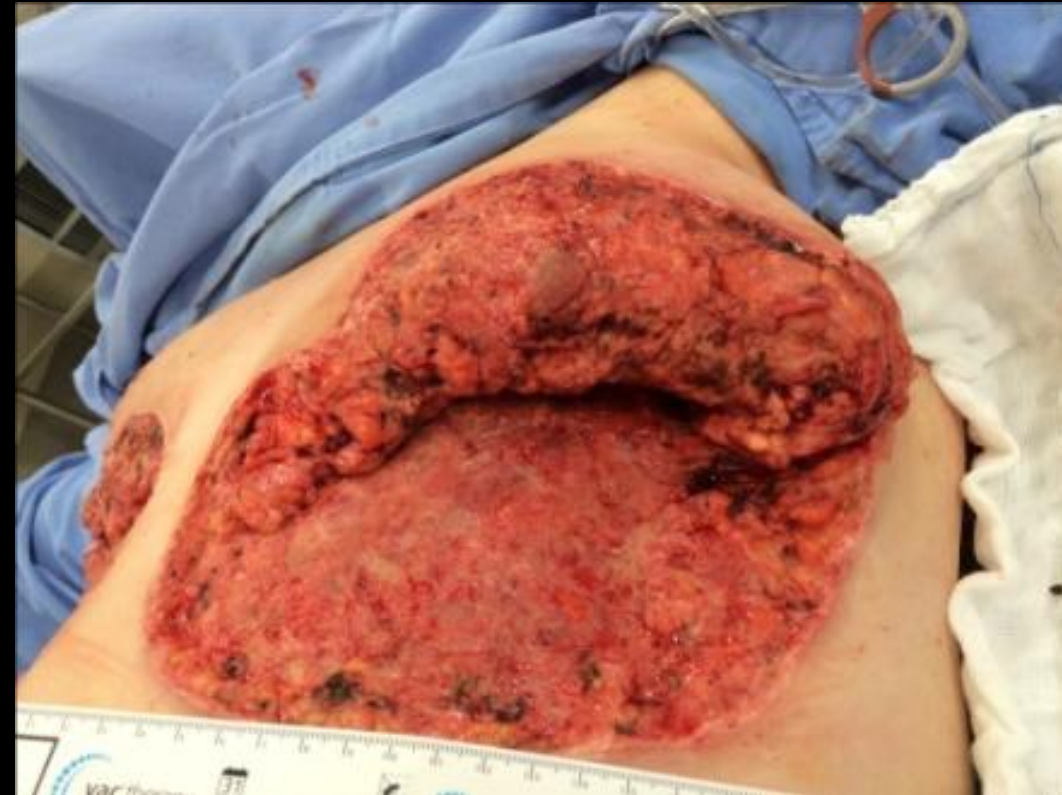

PATIENT GAV

DAY 18 – AFTER SECOND VAC



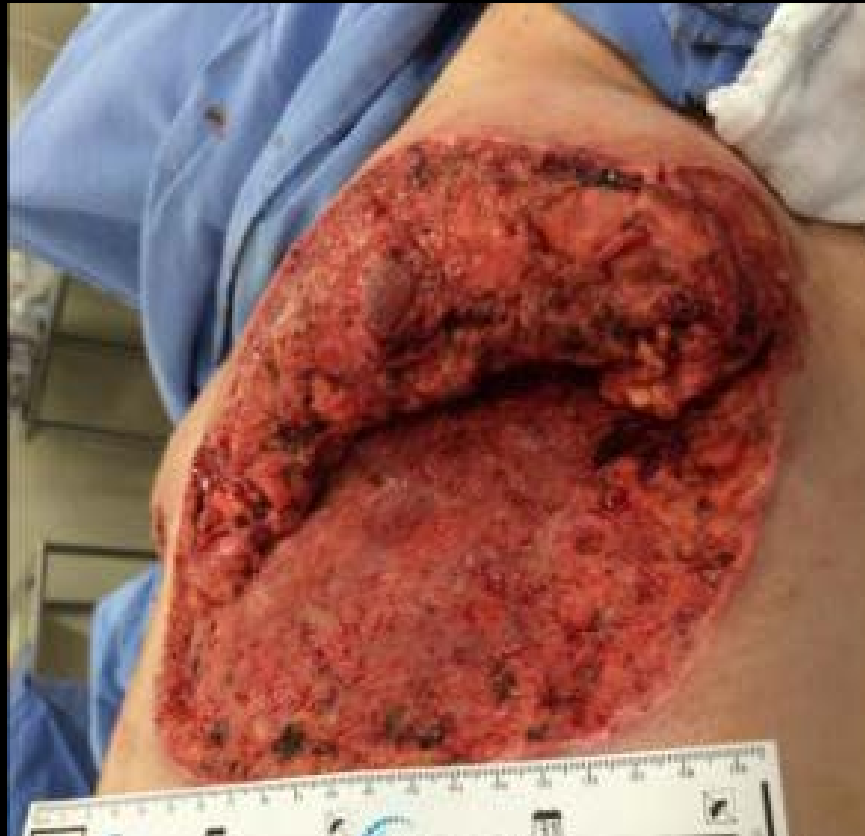

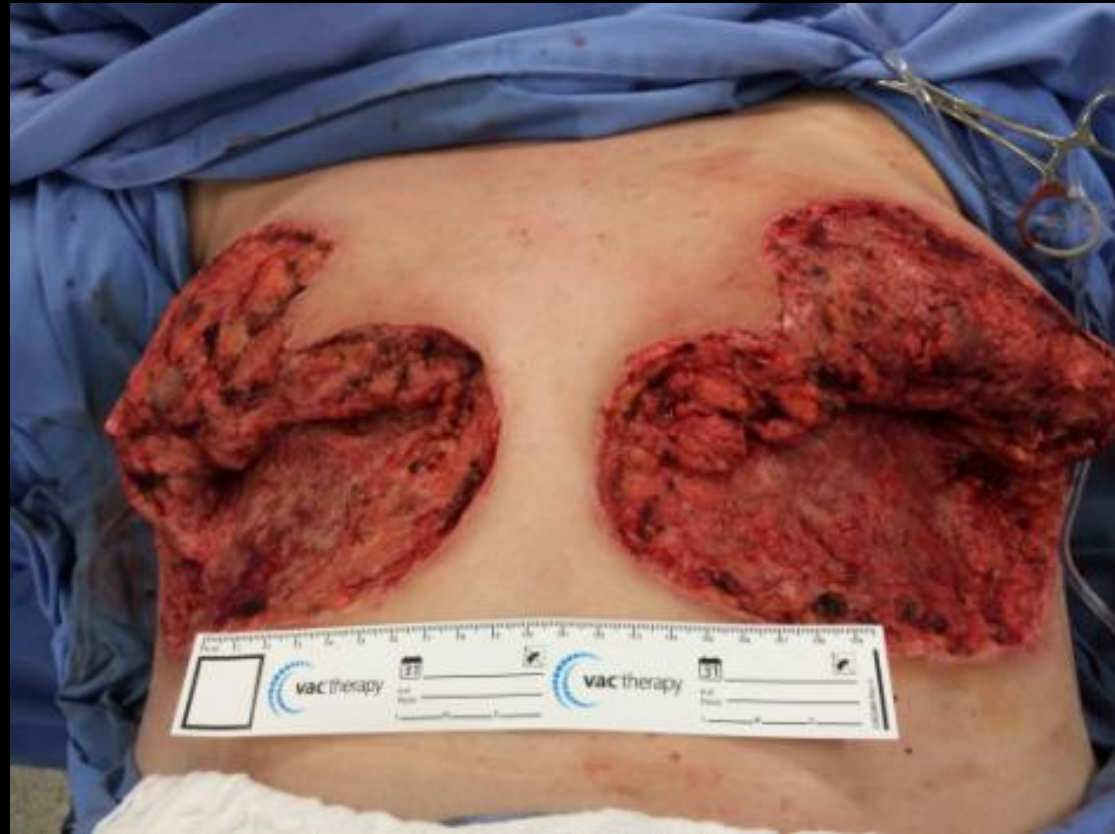

PATIENT GAV

DAY 21



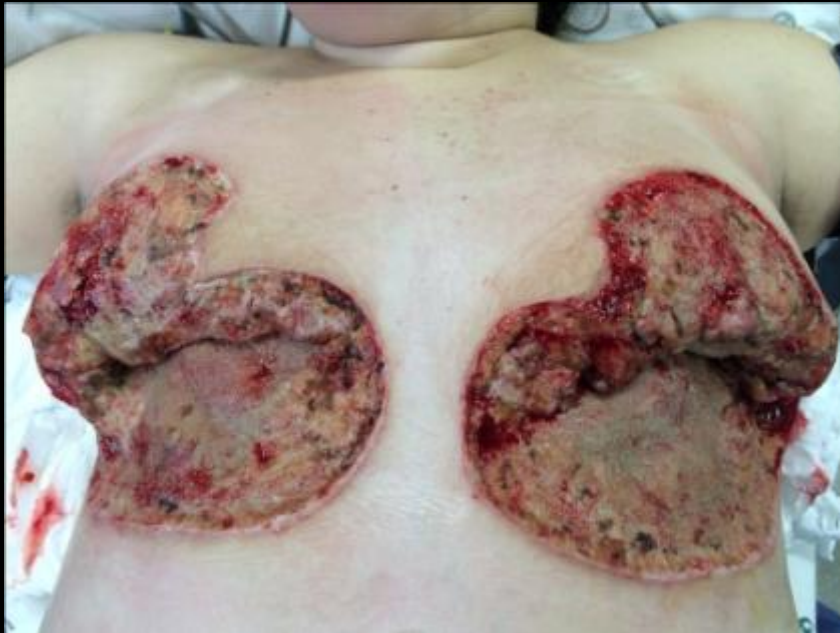

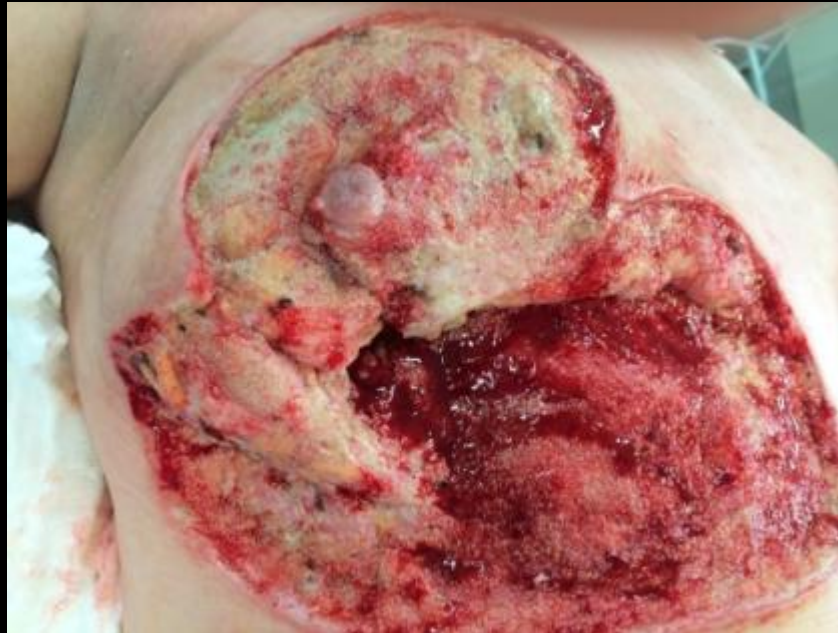

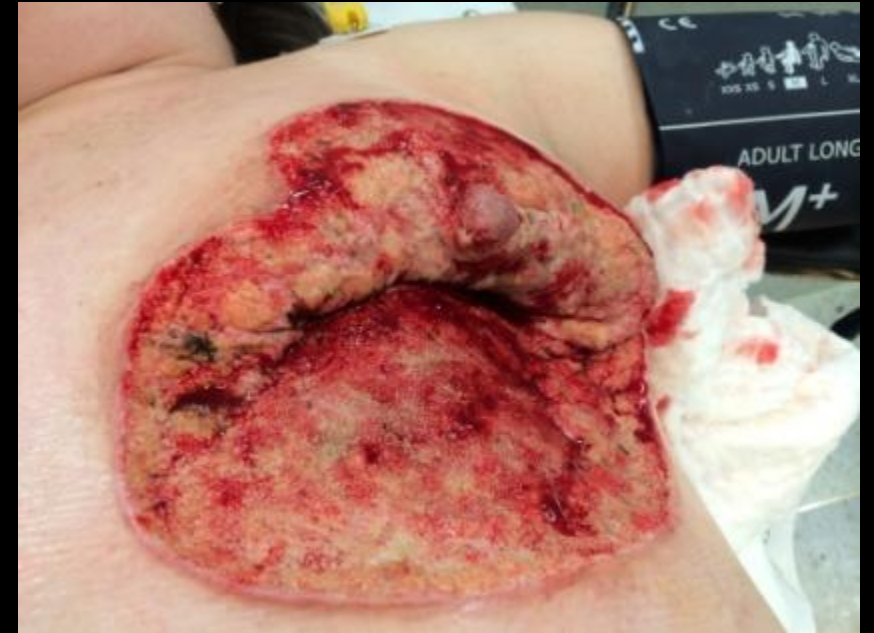

PATIENT GAV

DAY 21 – AFTER SUPERFICIAL DEBRIDEMENT – ORIGINAL GLANDULAR SUTURES STILL INTACT



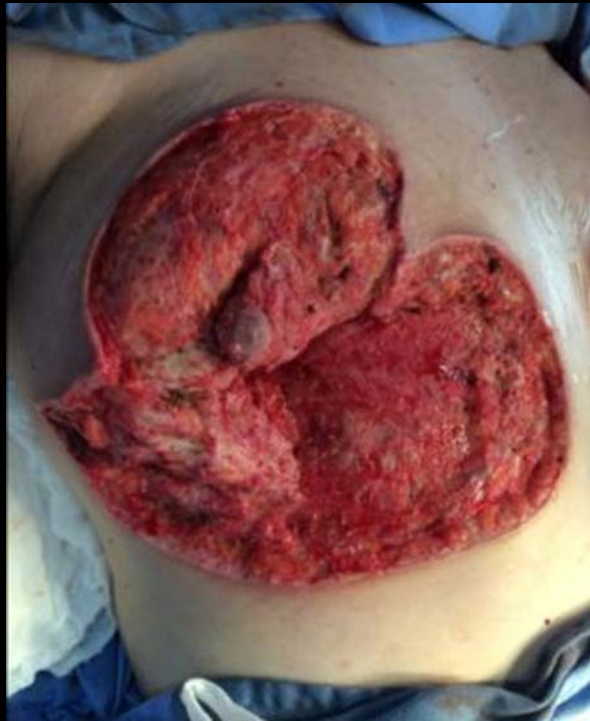

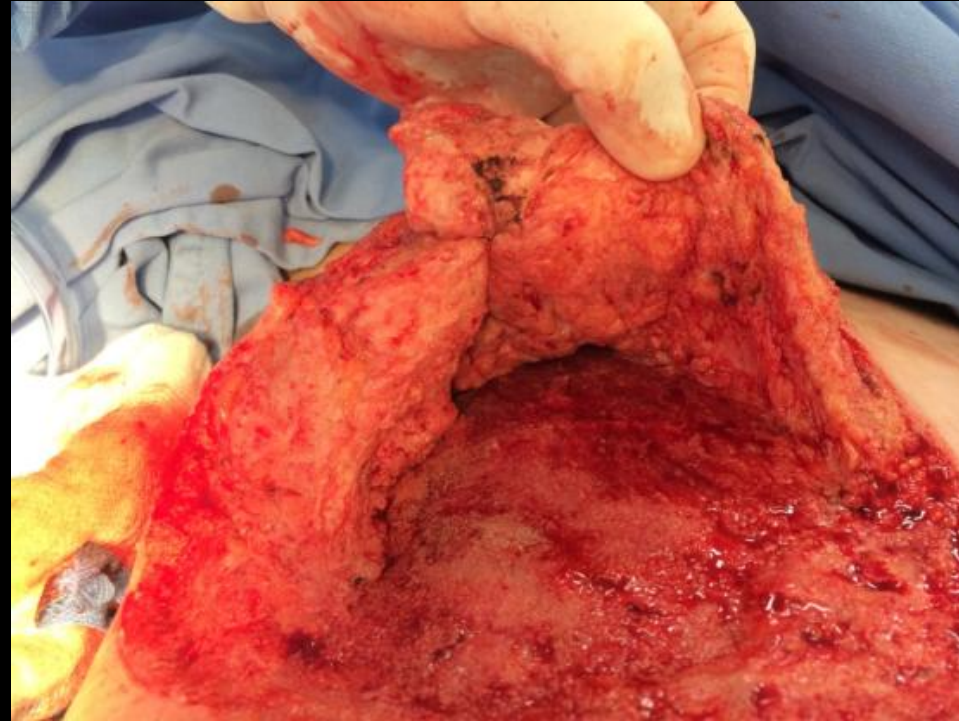

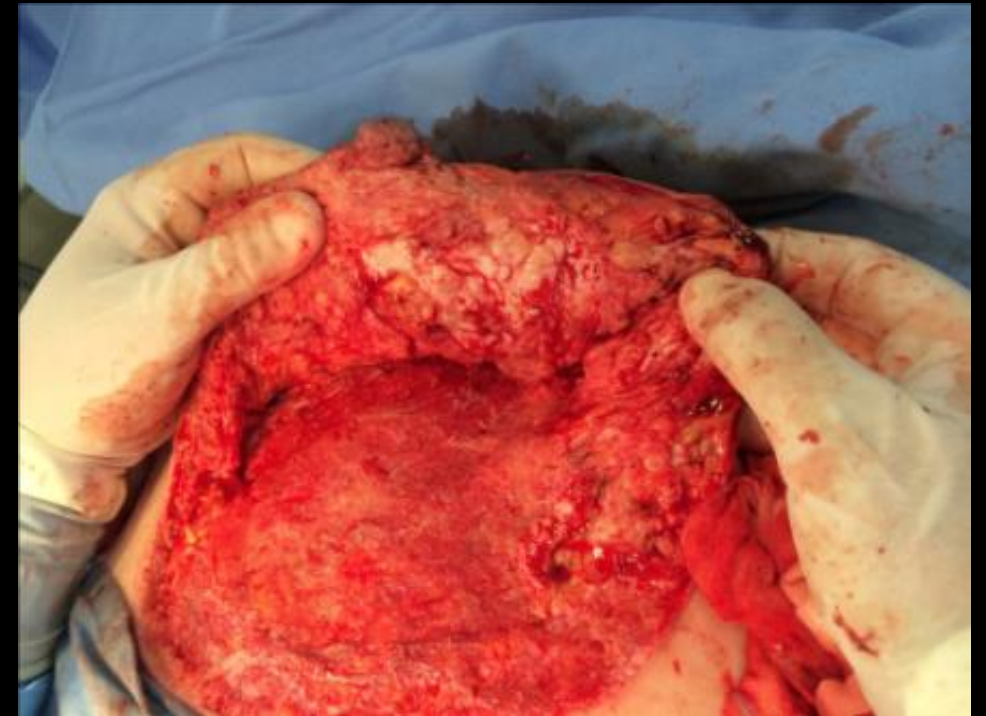

PATIENT GAV

DAY 23 - SOME ADHESION BETWEEN MAMMARY GLAND AND PECTORAL MUSCLE WAS OBSERVED



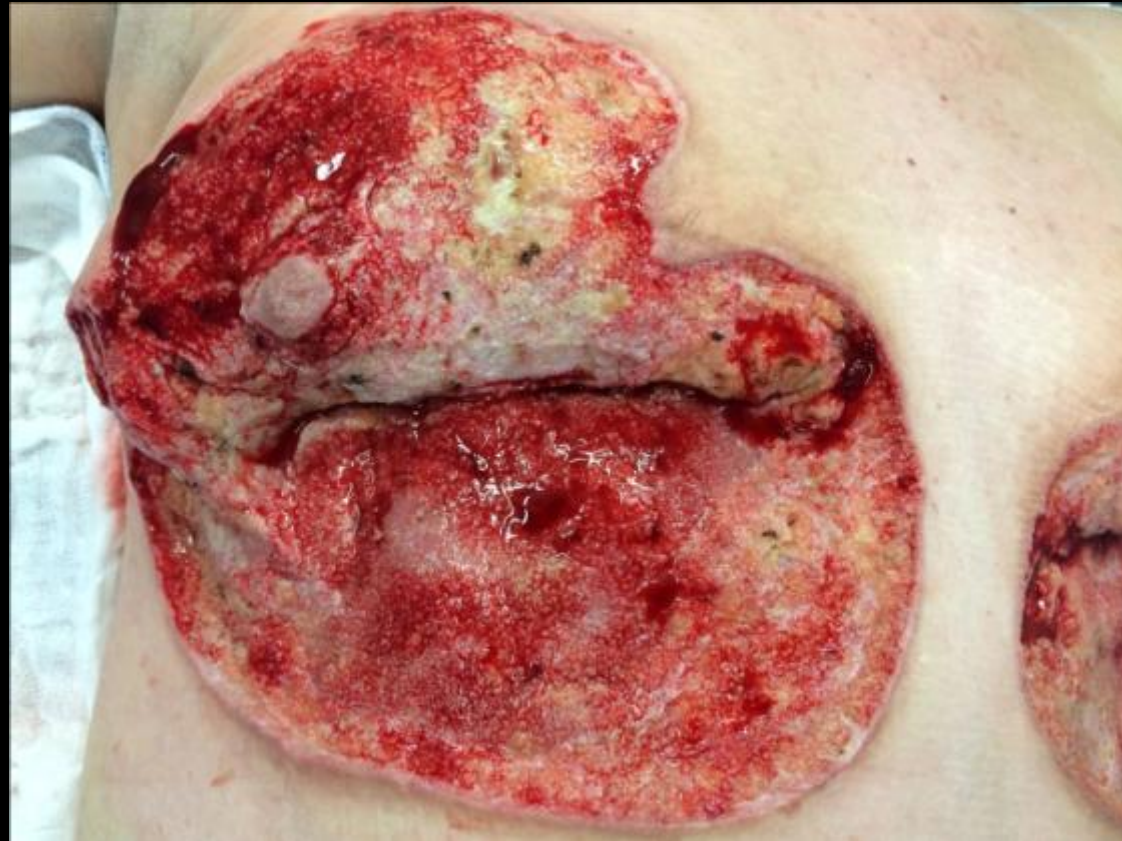

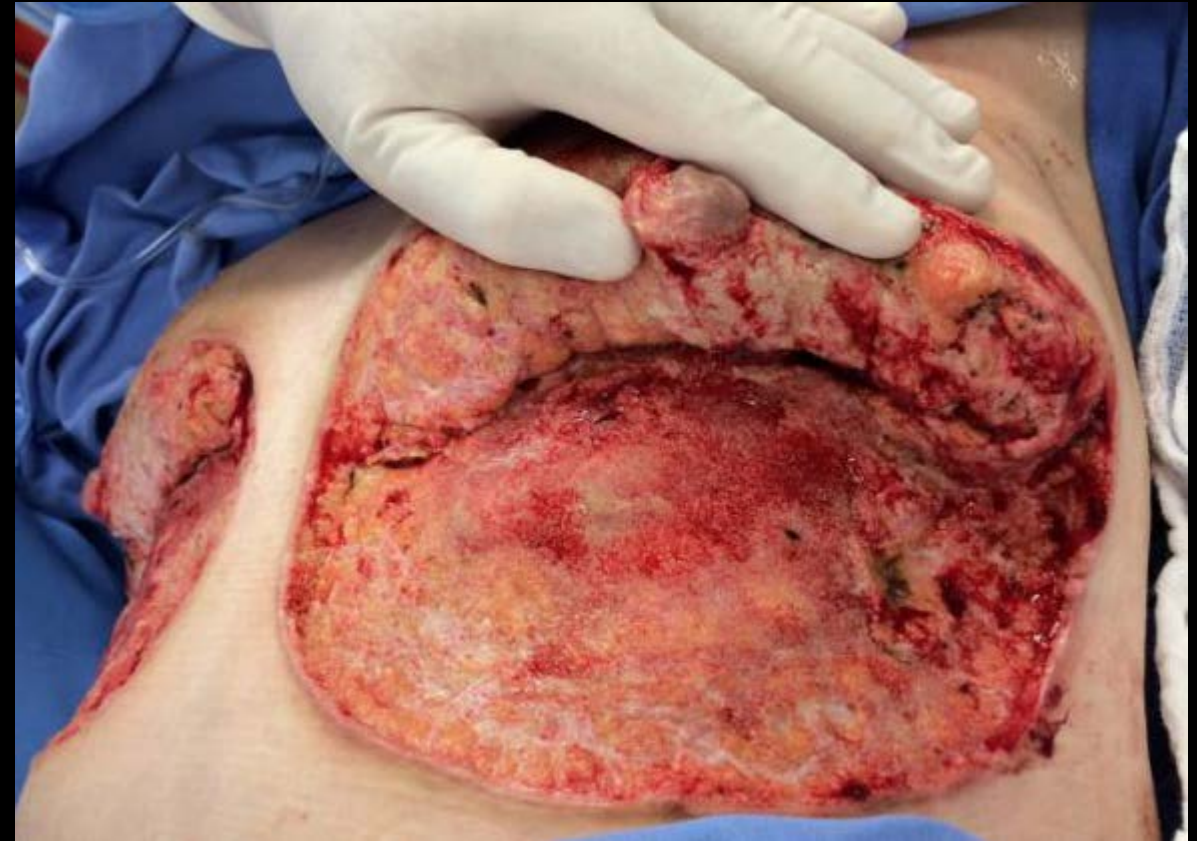

PATIENT GAV

DAY 26 - VAC WITH POLYVINYLIC FOAM



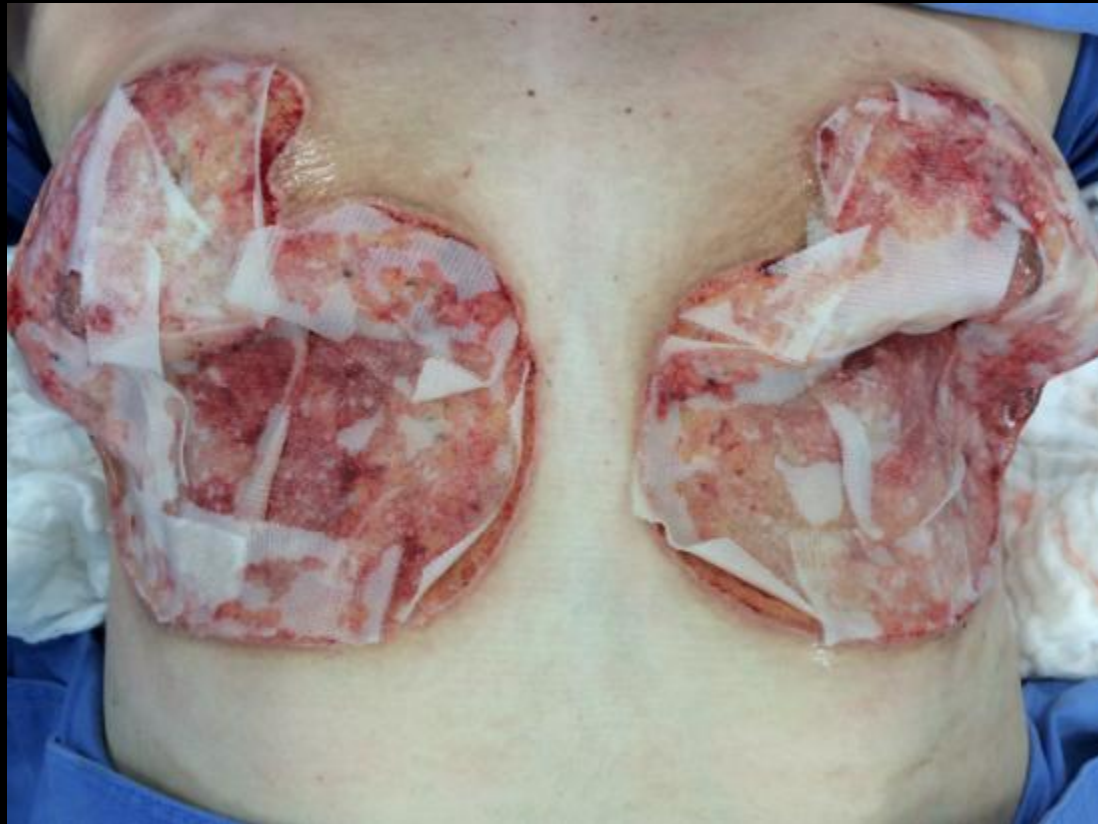

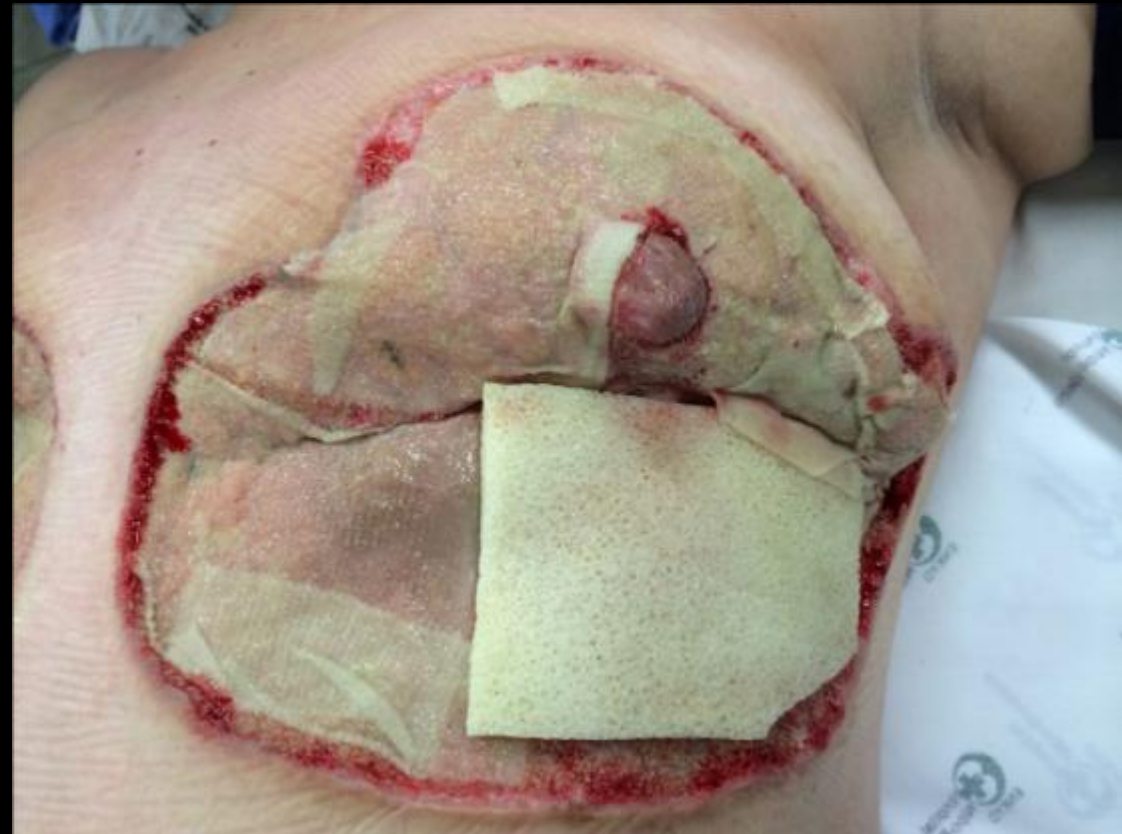

PATIENT GAV

DAY 29 – NYLON SUTURES TO HELP WOUND CLOSURE



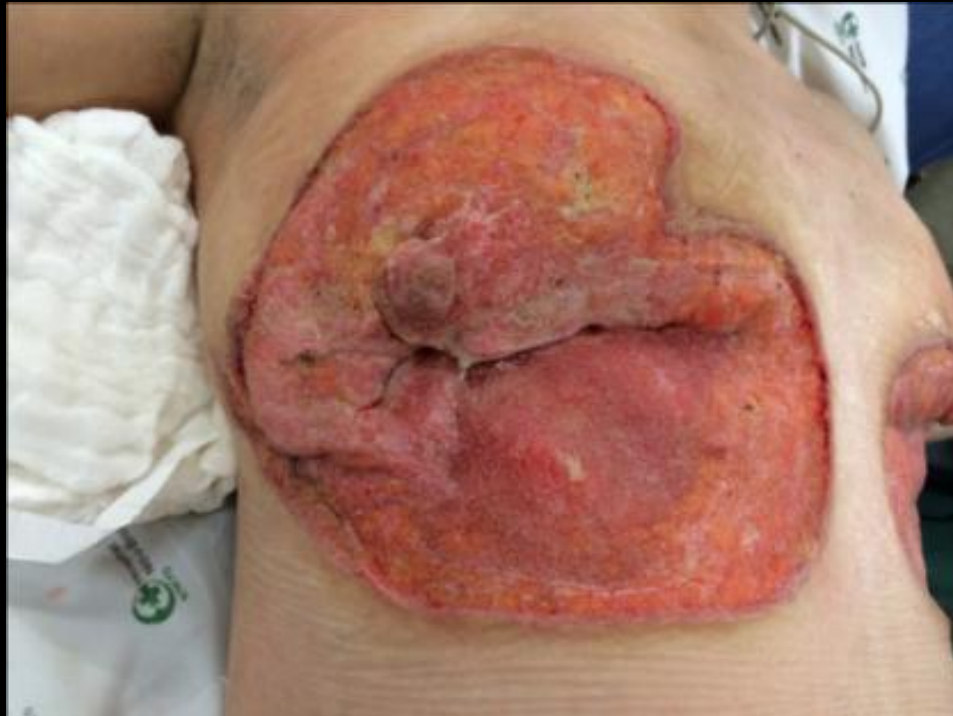

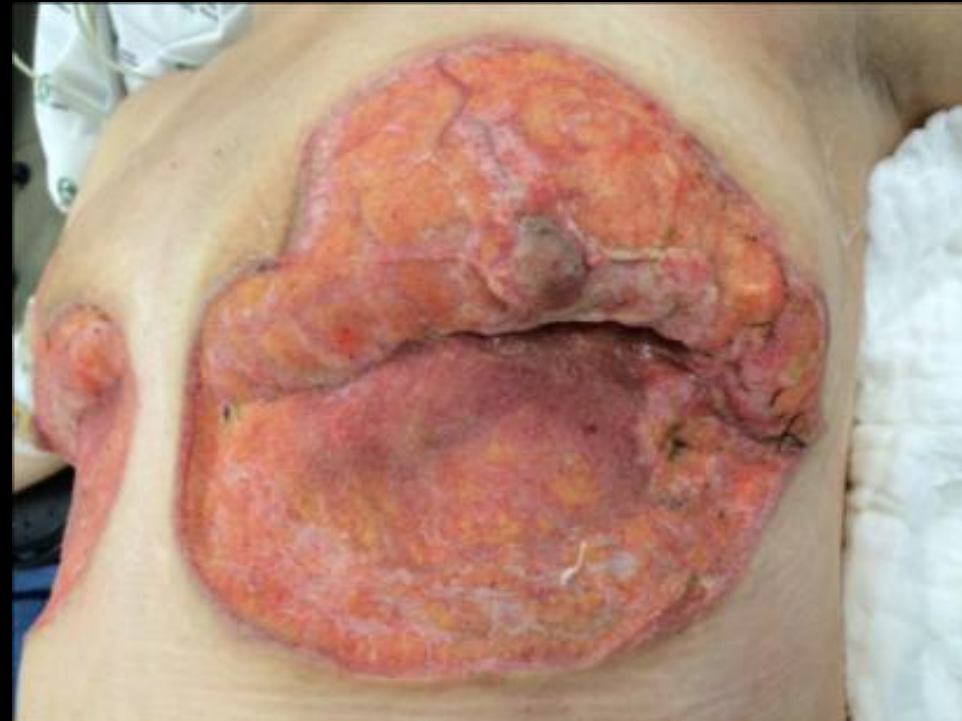

PATIENT GAV

DAY 31



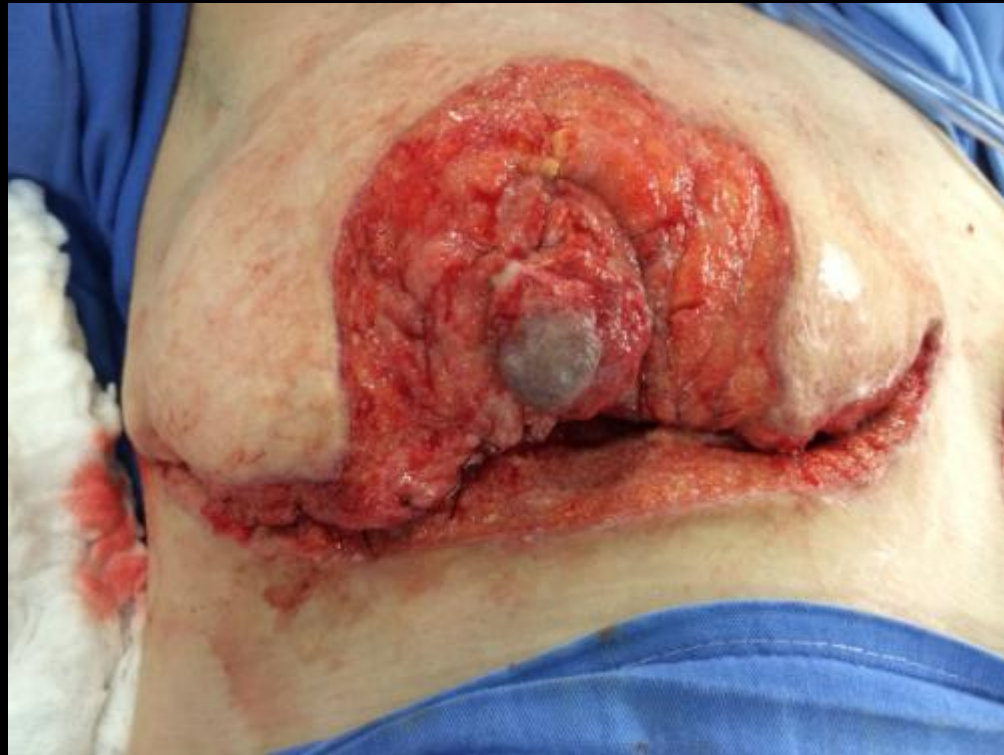

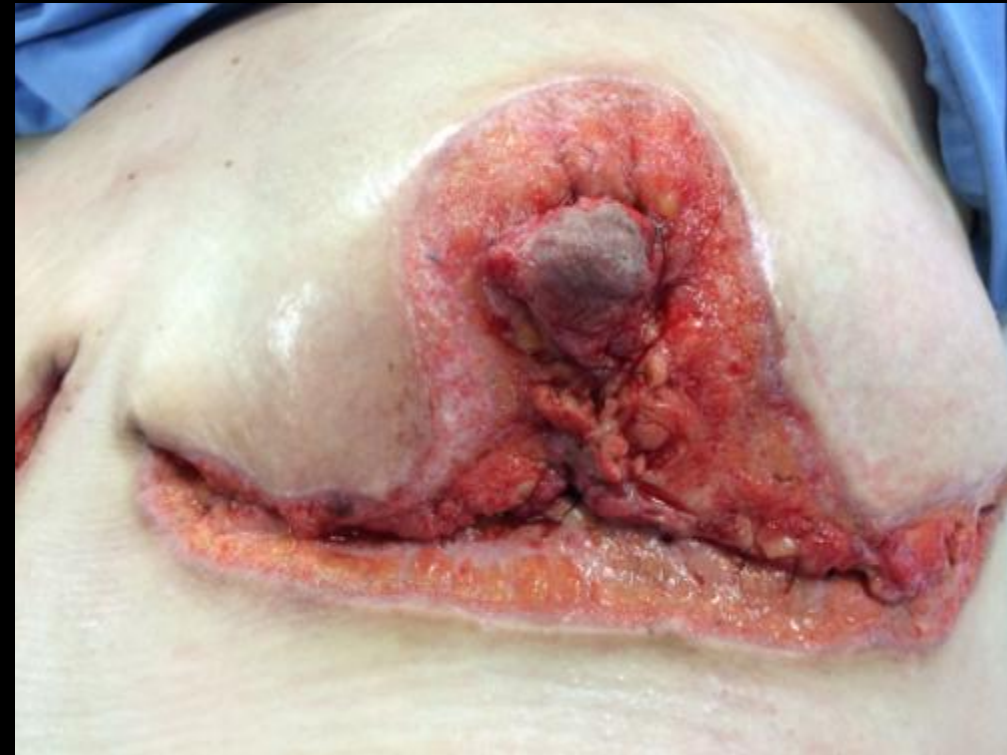

PATIENT GAV

DAY 35 – NIPPLE-AREOLA COMPLEX SYMMETRIZATION



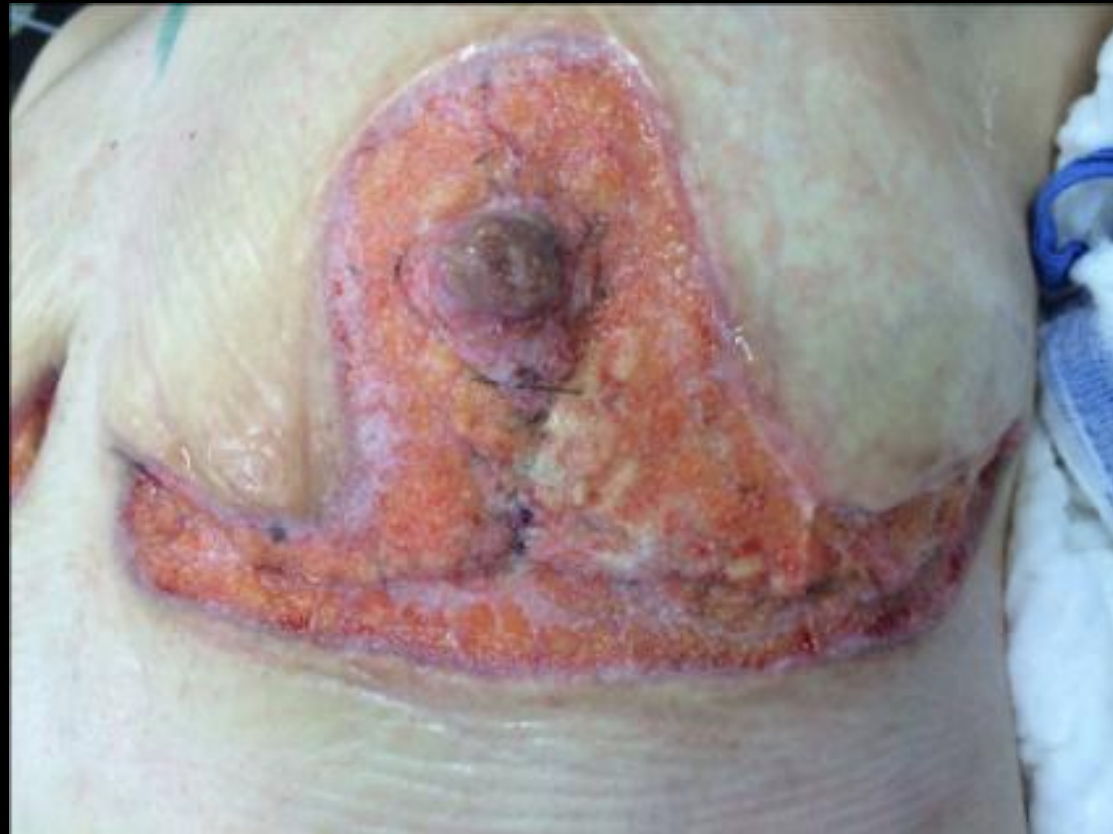

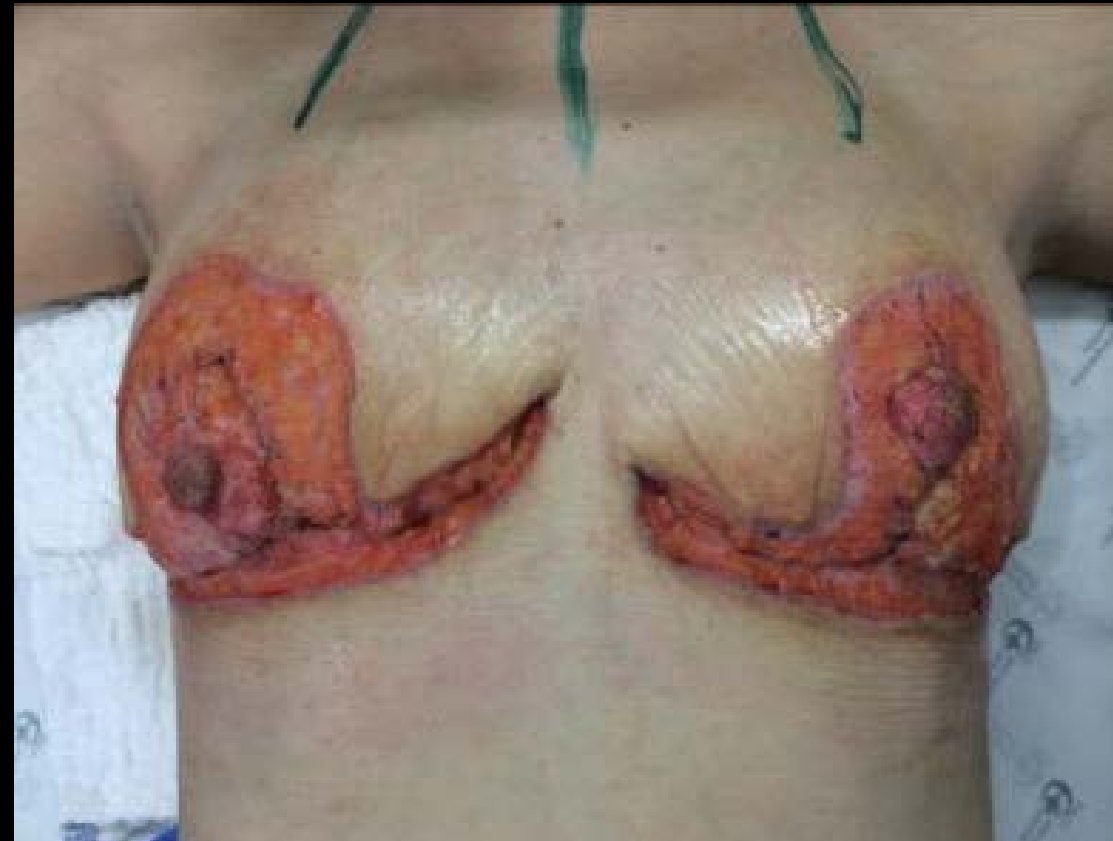

PATIENT GAV

DAY 38 – SEVENTH (LAST) VAC



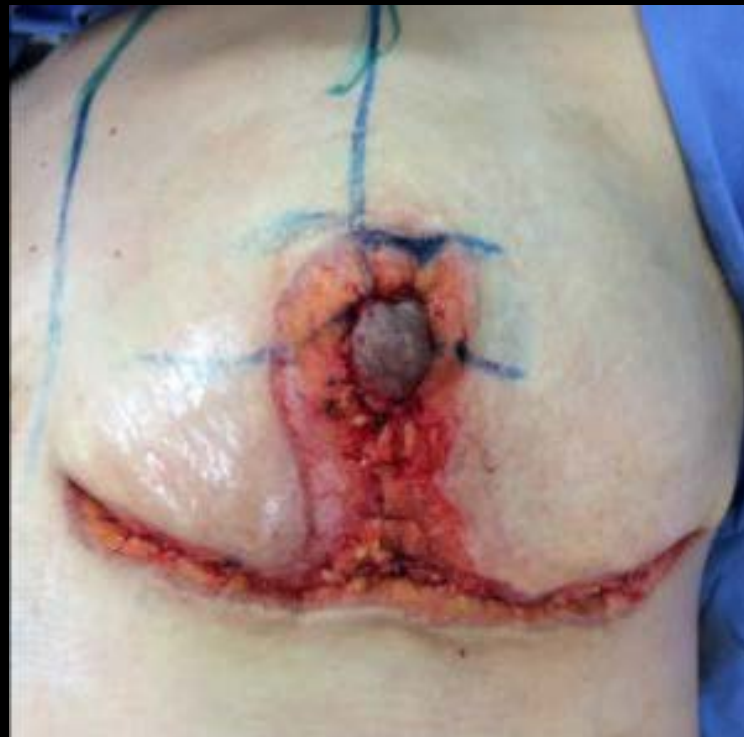

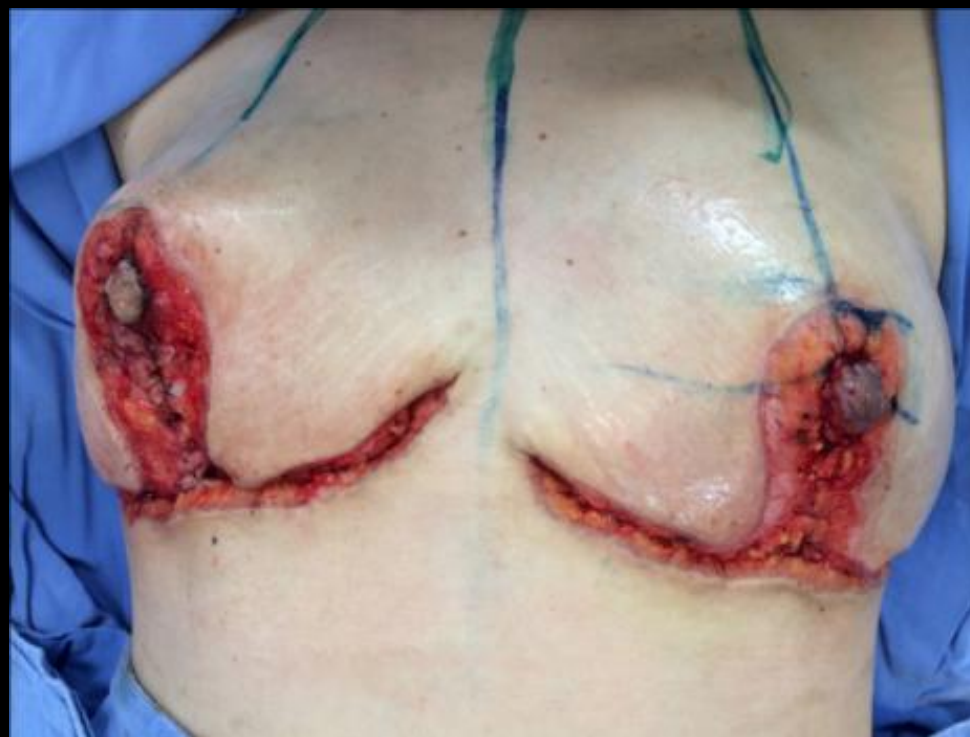

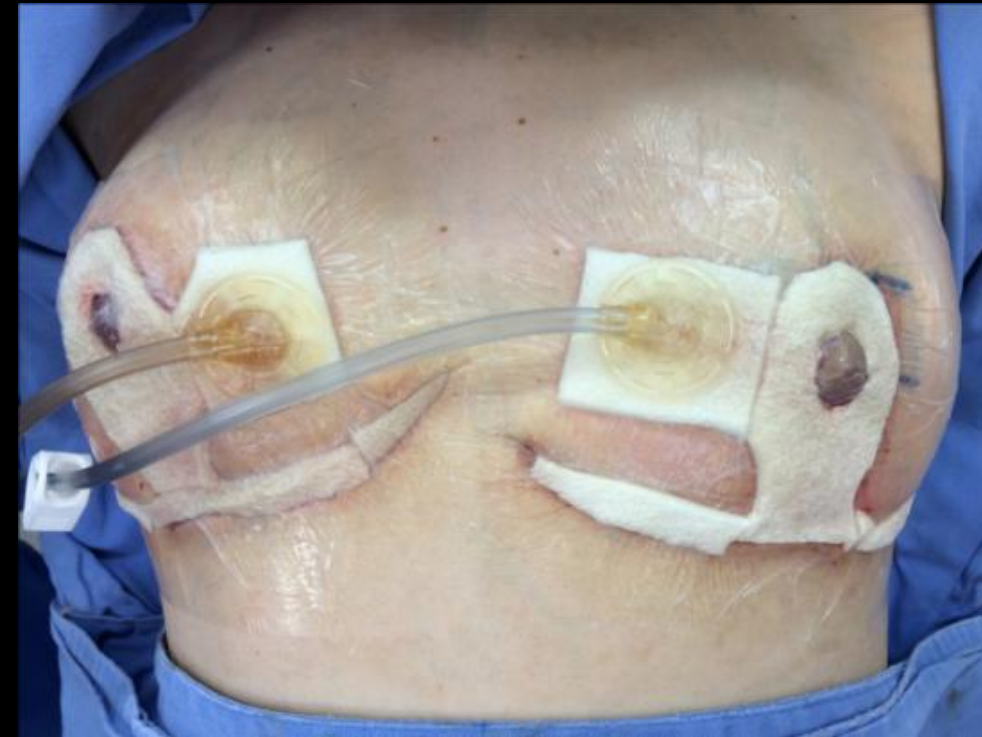

PATIENT GAV

DAY 40 – TISSUE APPROXIMATION WITH SUBCUTANEOUS SUTURES ONLY



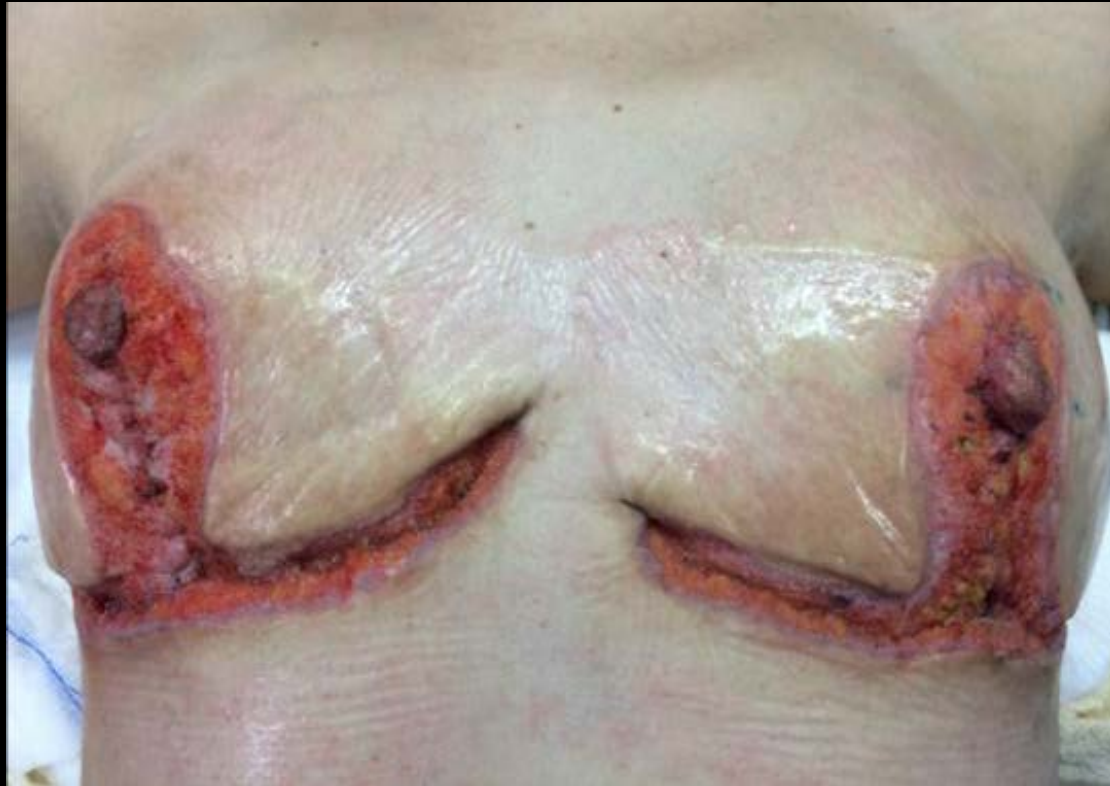

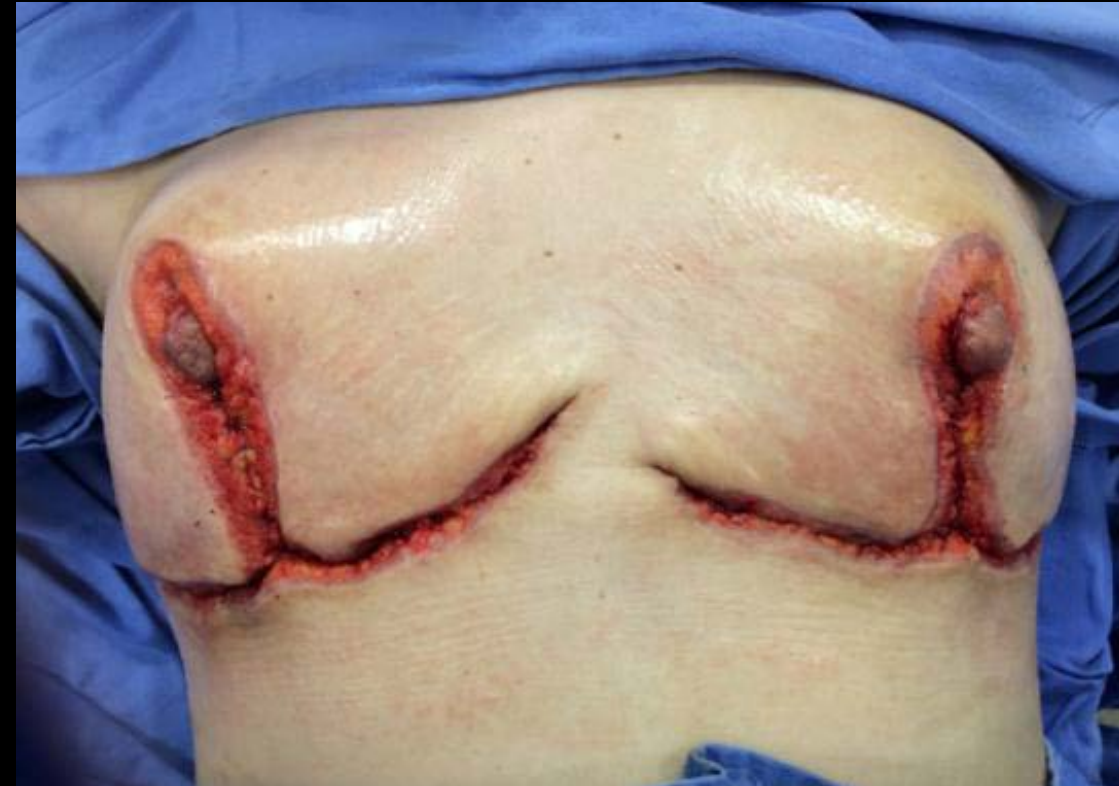

PATIENT GAV

DAY 56



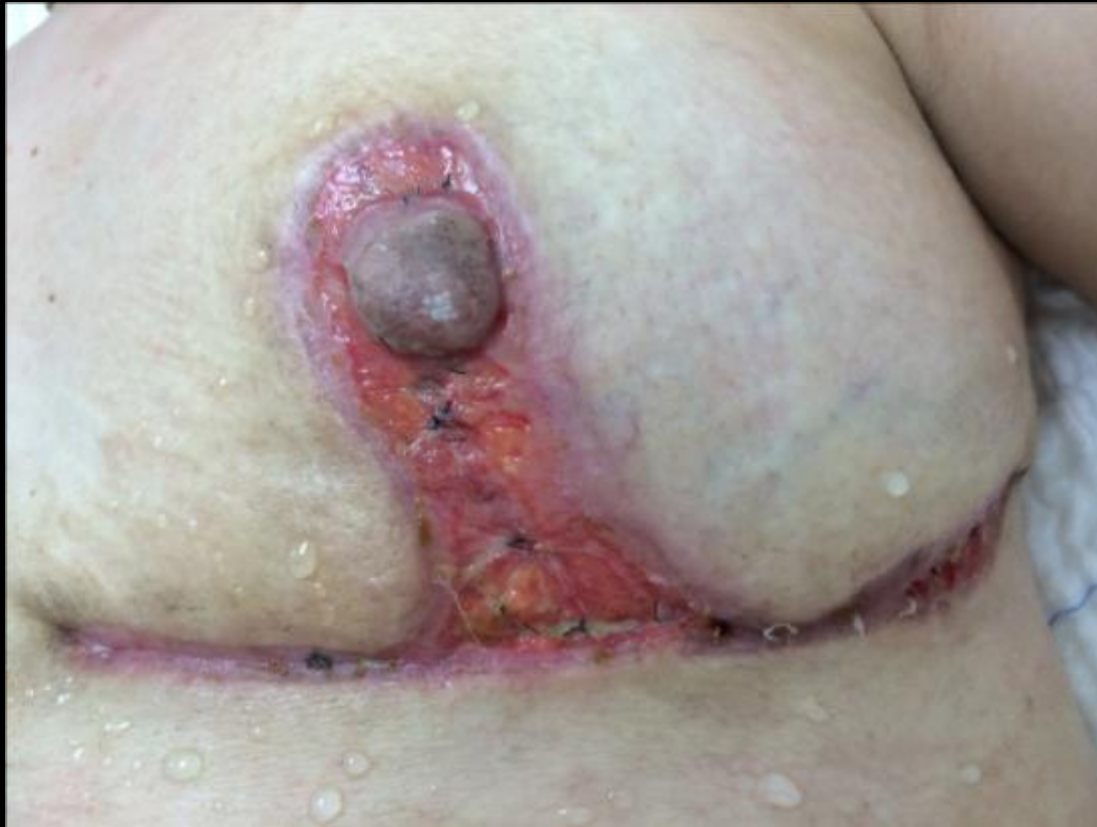

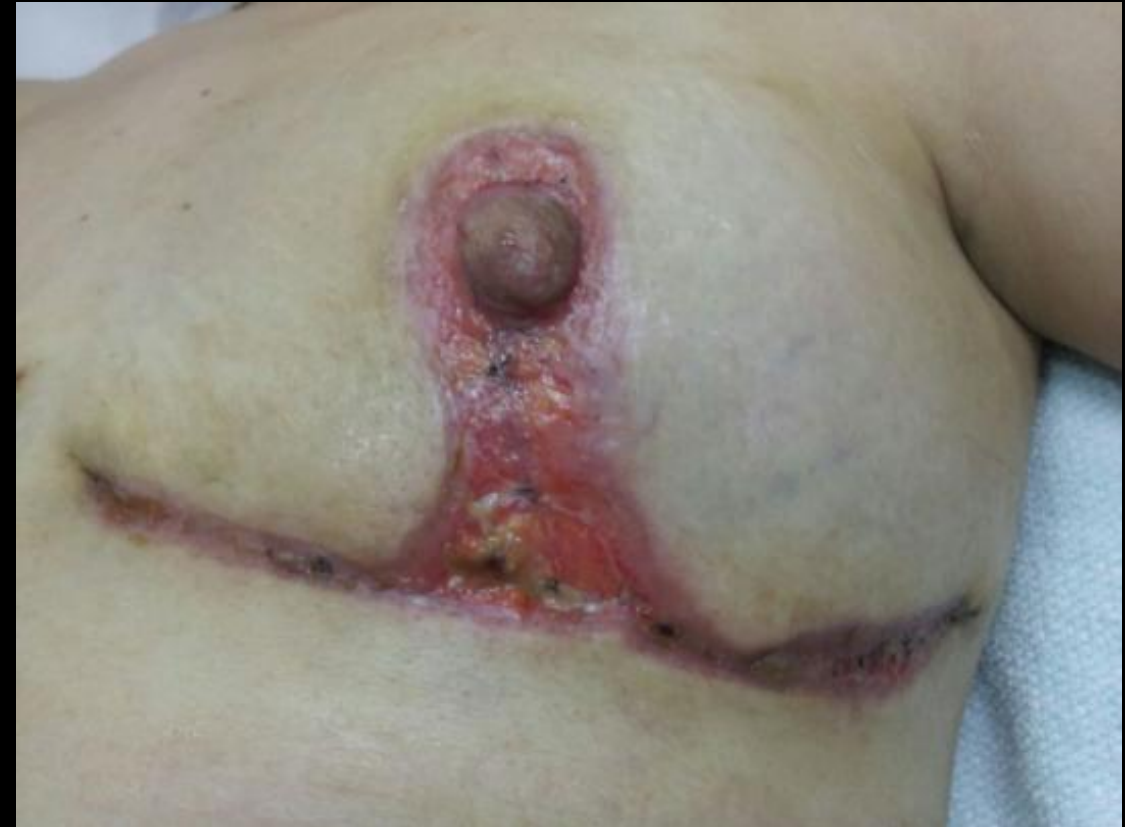

PATIENT GAV

DAY 77



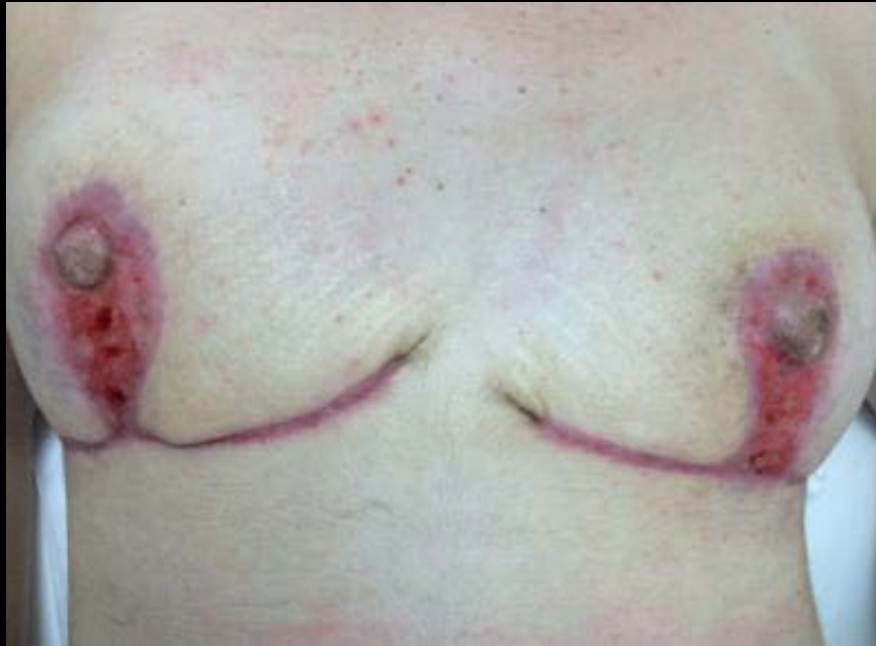

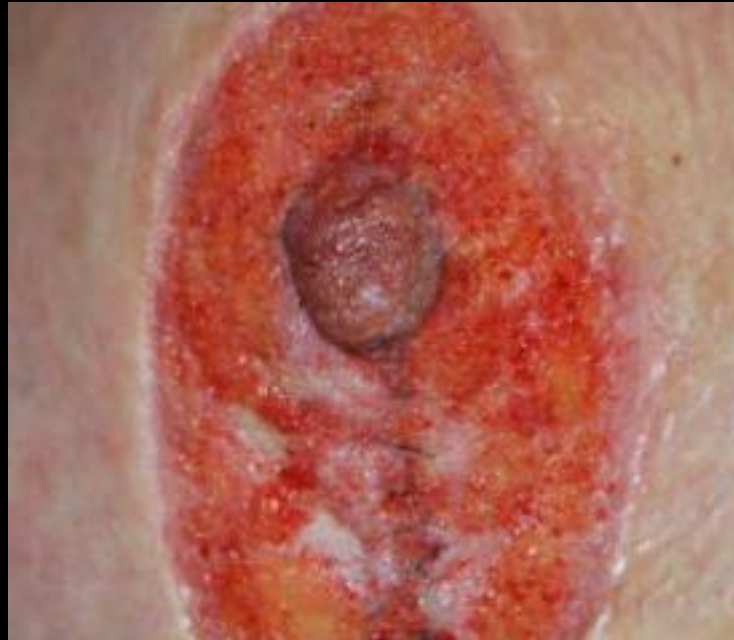

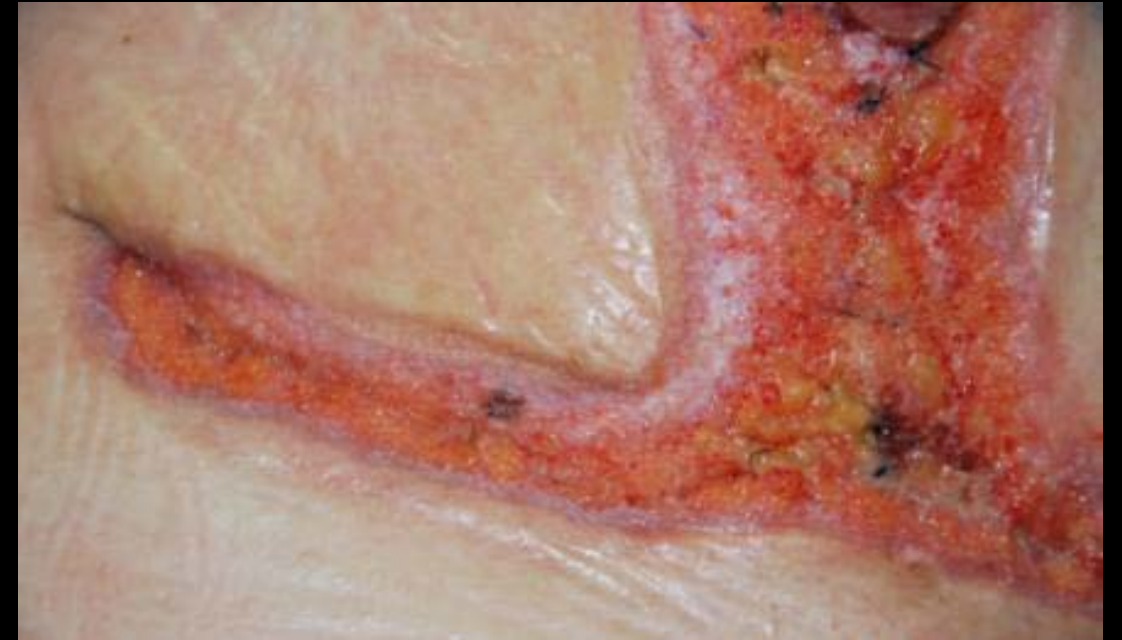

PATIENT GAV

DAY 77 – SILVER ALGINATE DRESSINGS

DAY 85



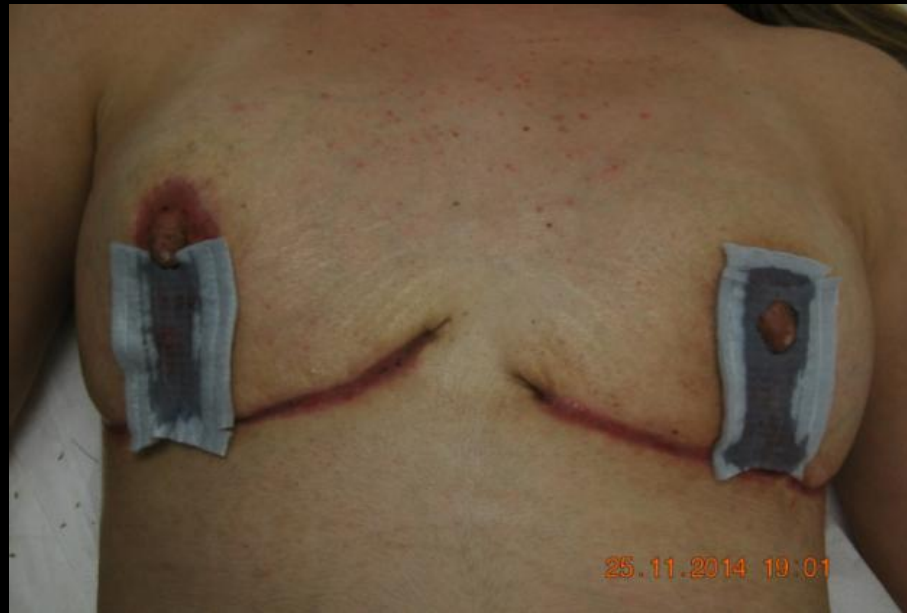

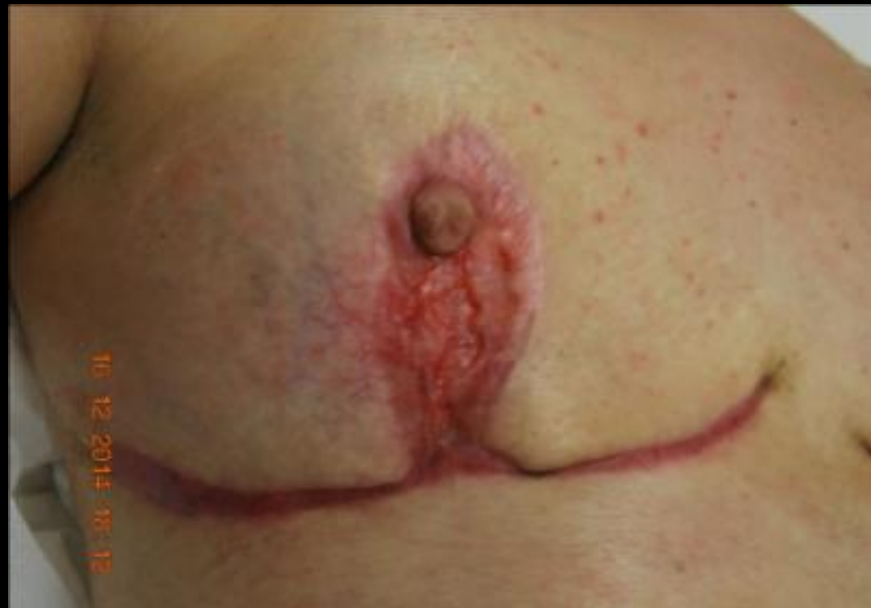

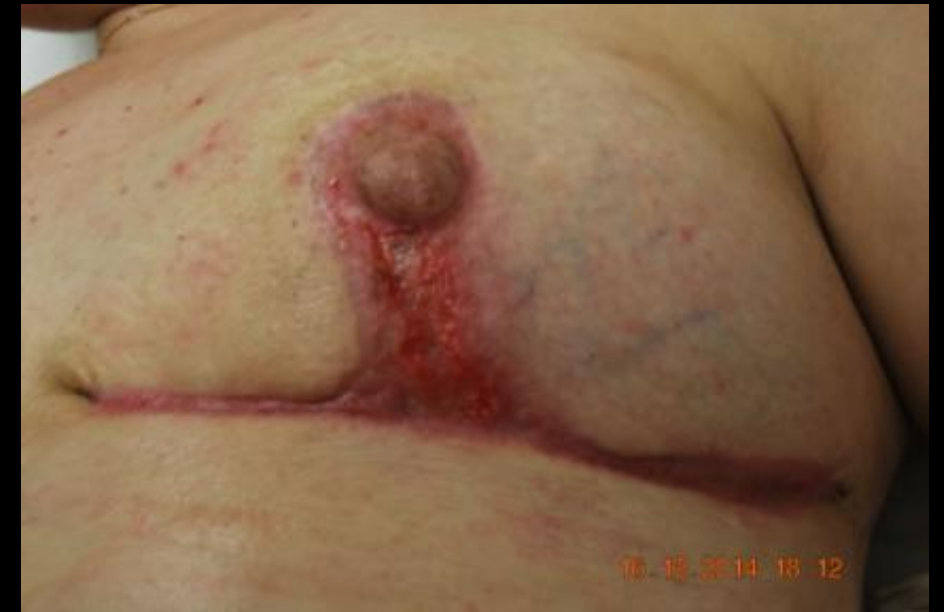

PATIENT GAV

6 MONTHS



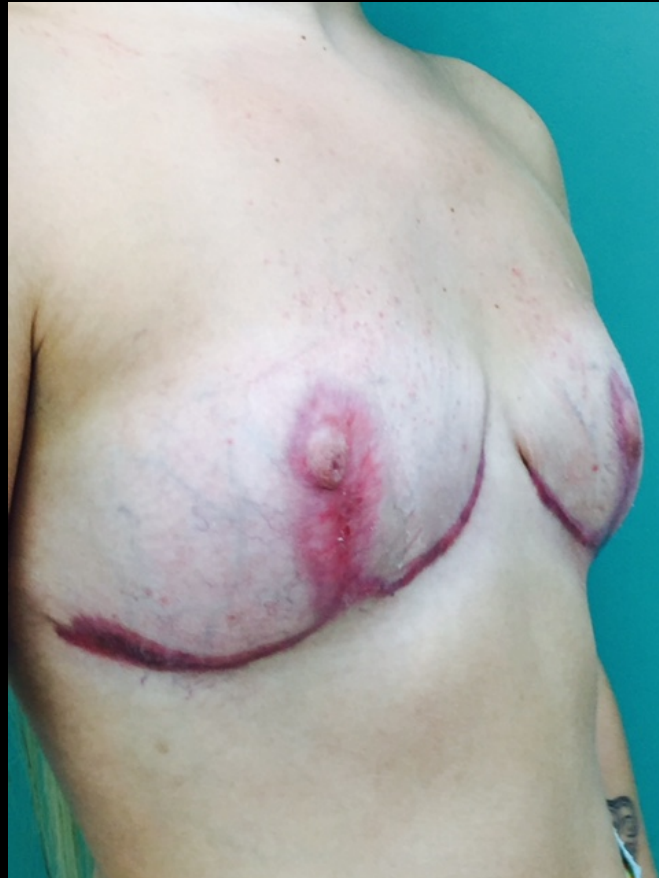

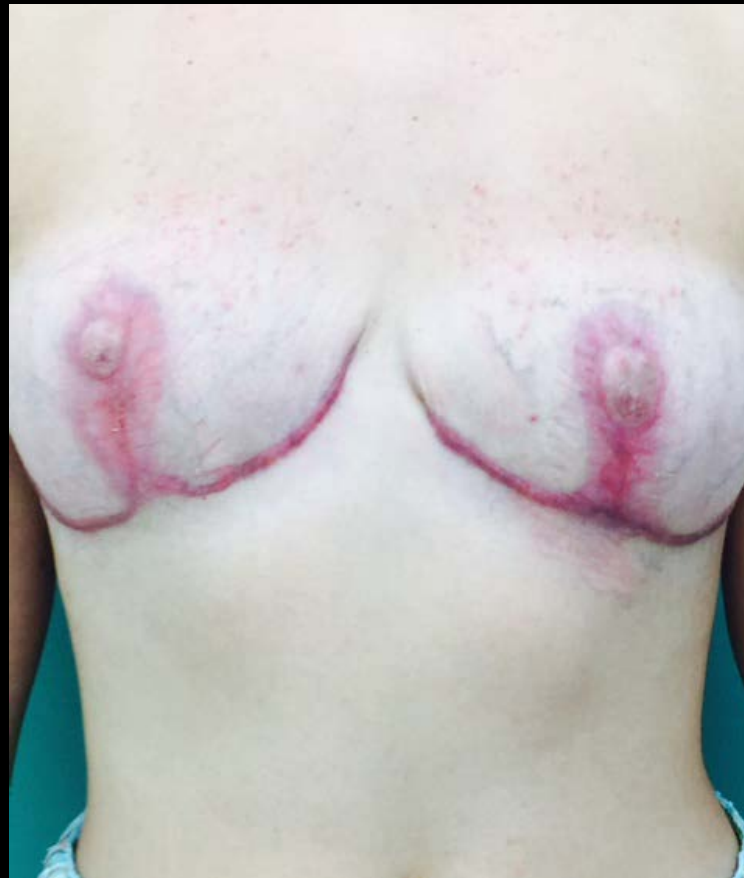

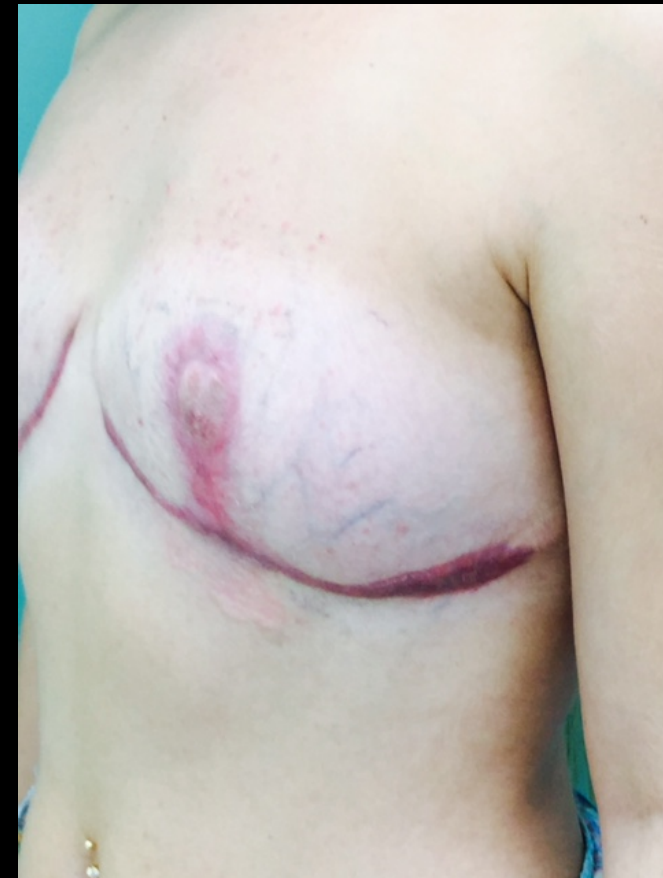

PATIENT GAV

13 MONTHS

