

**Online Supplemental Material 3. Patients better to “cut” than to “fill”**

- a. 37 years old patient with moderate fat prolapse. Transconjunctival lower eyelid blepharoplasty, fat pad ablation and skin CO<sub>2</sub> laser resurfacing Active FX.



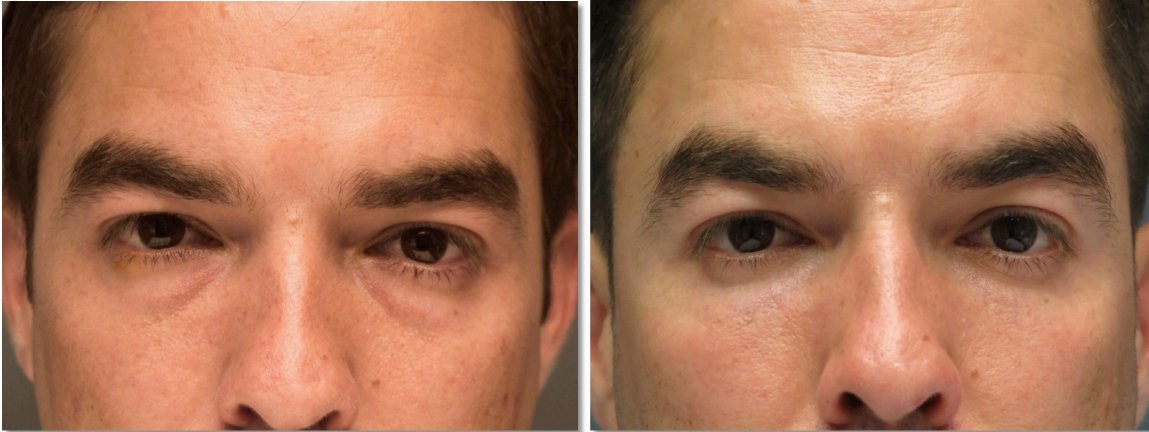

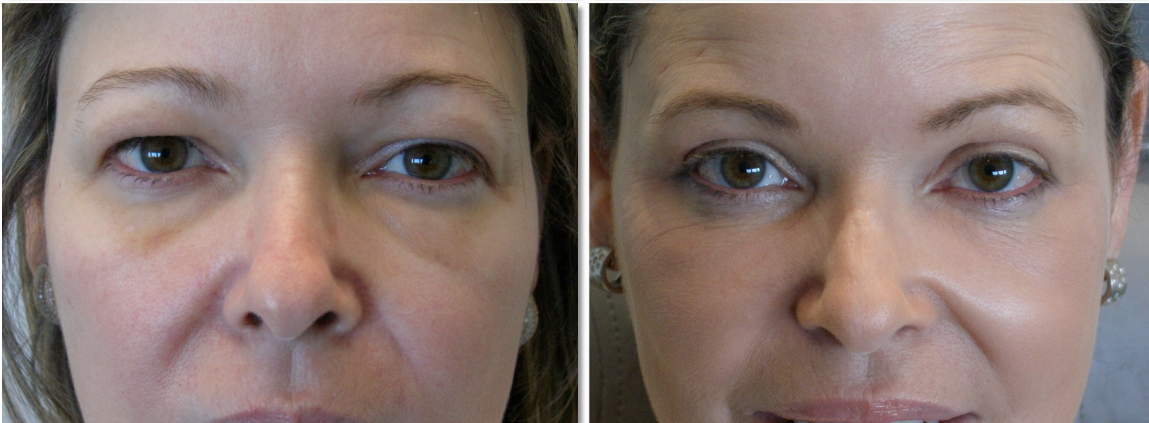

- b. 56-year-old patient with chronic periocular edema and after upper and lower eyelids blepharoplasty with lower eyelid skin CO<sub>2</sub> laser resurfacing.