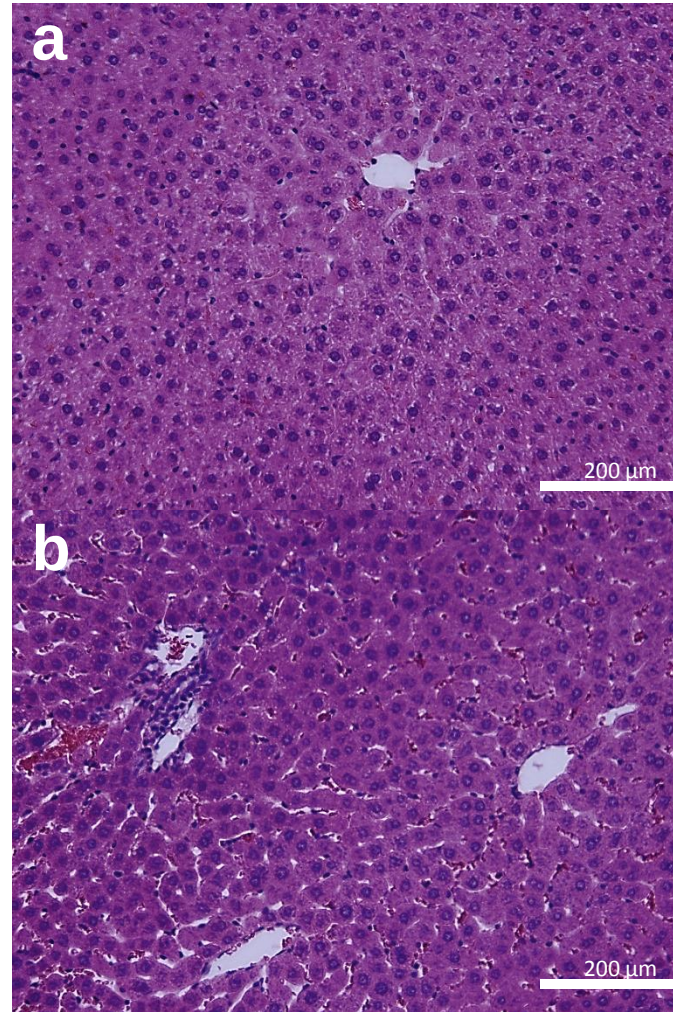




Liver Histology. (a) H&E staining of SRT-PP rat liver (40X). (b) H&E staining of PP rat liver (40X).