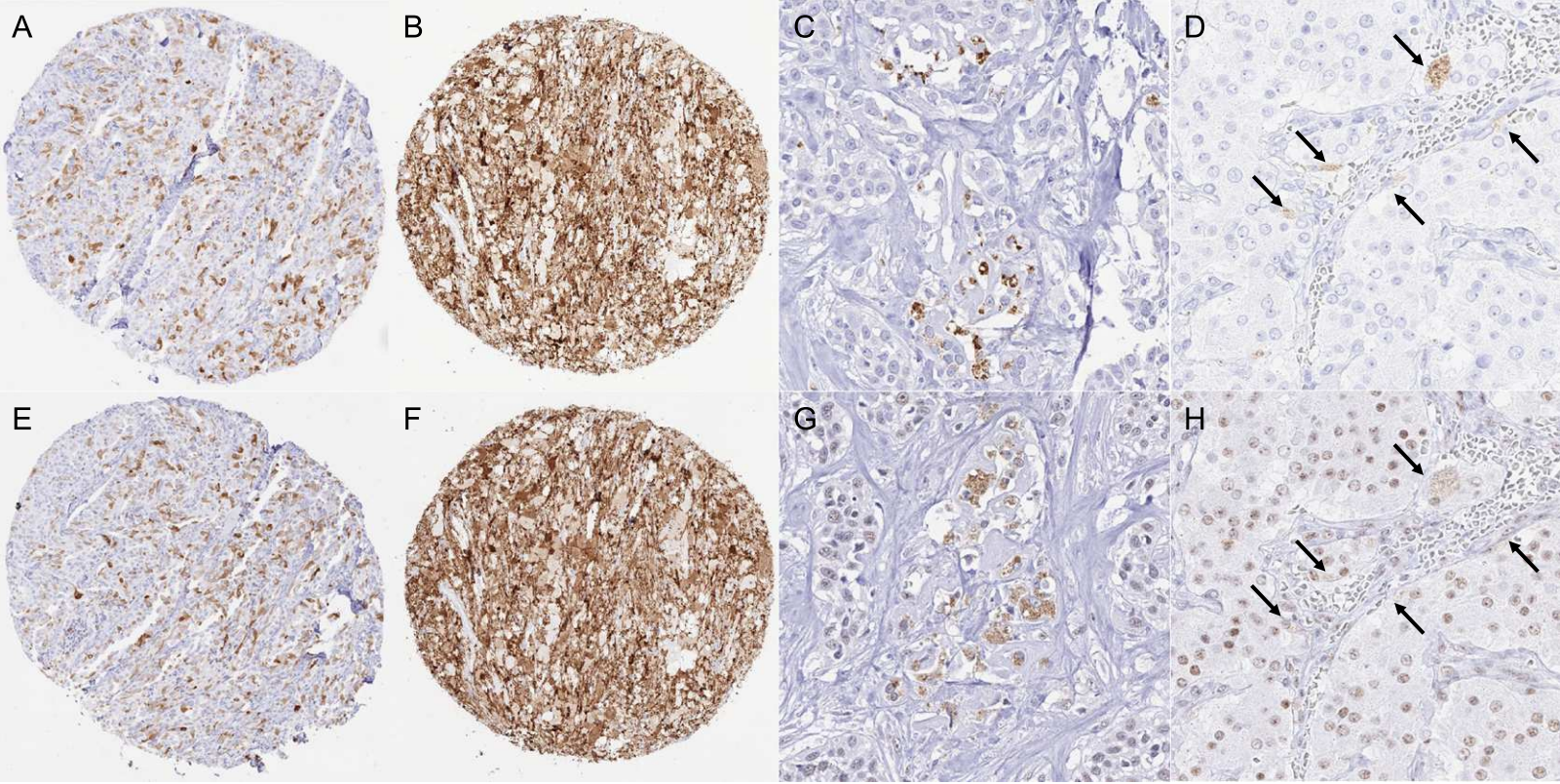

Supplementary Figure 2: Comparison of GAD2 immunostaining in four non-neuroendocrine tumors detected with antibody clones MSVA-602M (A-D) and EPR22952-70 (E-H). A/E) medullary thyroid carcinoma, B/F) ganglioneuroma, C/G) anaplastic thyroid carcinoma, D/H) paraganglioma (arrowheads indicate GAD2 positive sustentacular cells; EPR22952-70 shows non-specific nuclear staining in chief (paraganglia) cells).